

INPAINTING OF DENTAL PANORAMIC TOMOGRAPHY VIA DEEP LEARNING METHOD

Br. Syafie Nizam

Dr. Mohd Adli Md Ali

Dr. Ahmad Faisal Ismail



Hello!

Dr Adli

Dept. Physics IIUM

Field of Research:

- Clinical Ai
- Particle Physics
- Medical Physics

You can find me at:

- qunox@iium.edu.my



Br Syafie

Dept. Physics IIUM

Field of Research:

- Clinical Ai
- Ai Arts

You can find me at:

- syafie.nzm@gmail.com



1. Inpainting & Artificial Intelligence

Art Restoration



↓ Inpainting

Fig. 1. Workshop of Duccio di Buoninsegna (Ugolino di Nerio?), *The Virgin and Child Enthroned with Four Saints*, ca. 1305–10. Tempera on panel, 45 $\frac{3}{4}$ x 28 $\frac{3}{8}$ in. (116.2 x 71.4 cm). Yale University Art Gallery, Gift of Hannah D. and Louis M. Rabinowitz, 1959.15.17. During current restoration

Hand Coloring



Print by Stillfried &
Anderson between
1875 and 1885





Image Inpainting for Irregular Holes Using Partial Convolutions

Guilin Liu Fitsum A. Reda Kevin J. Shih Ting-Chun Wang
Andrew Tao Bryan Catanzaro

NVIDIA Corporation

Fig.1. Masked images and corresponding inpainted results using our partial-convolution based network.

2. Artifact In Medical Imaging

Medical Imaging



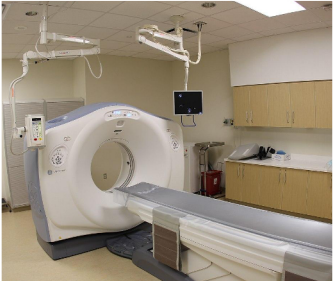

CT-Scan



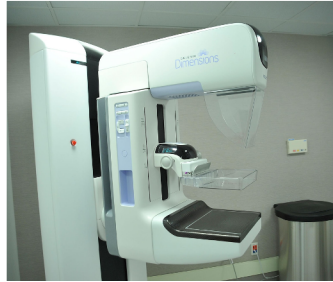

Mammogram



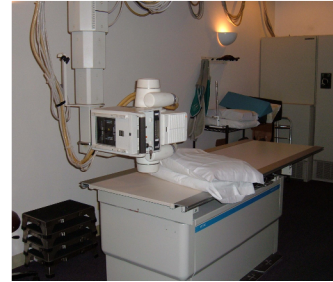

X-Ray



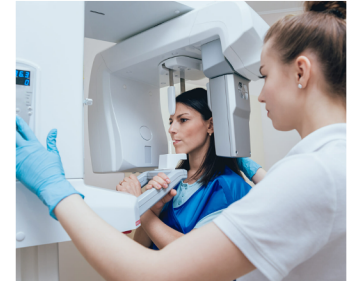

CBCT

Cone-Beam CT

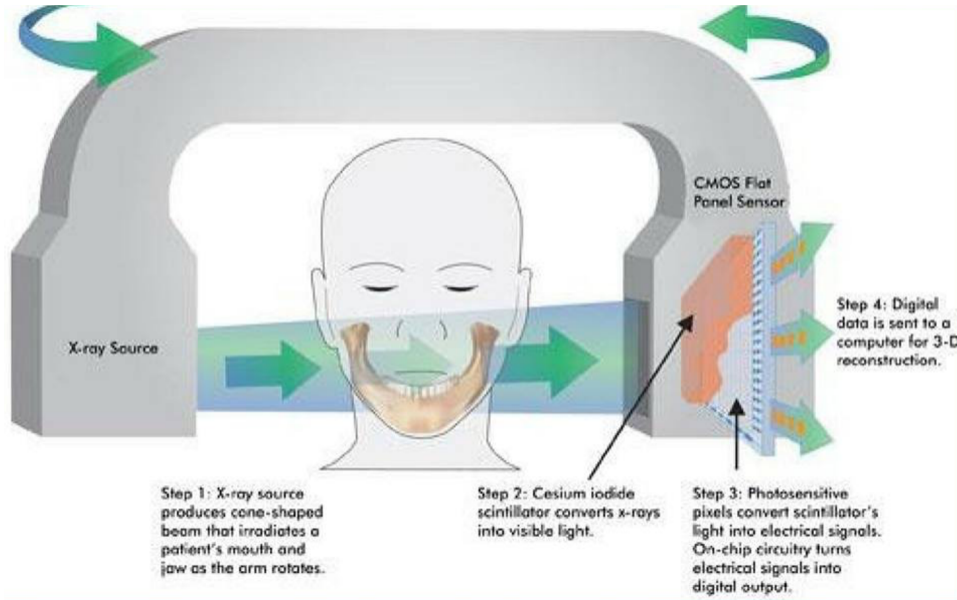

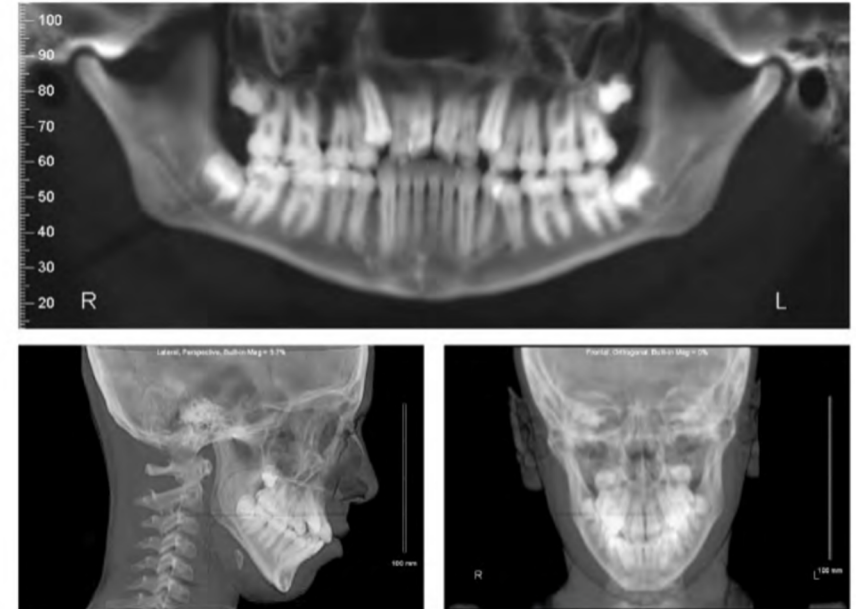

Image Artifact

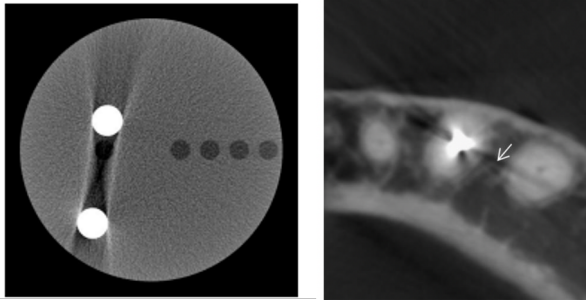

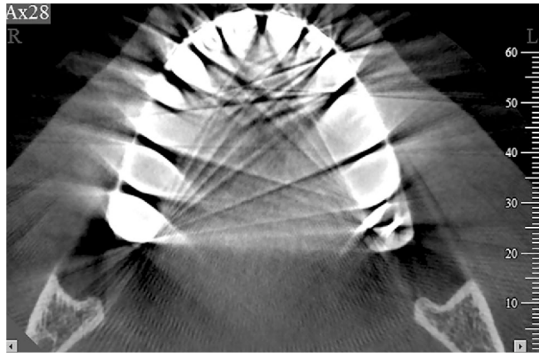

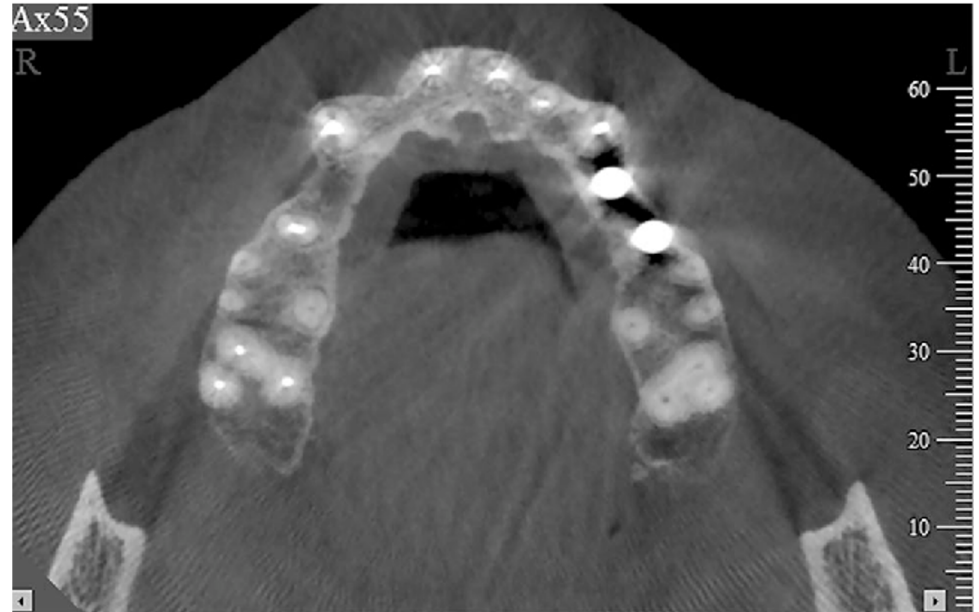

Image Artifact

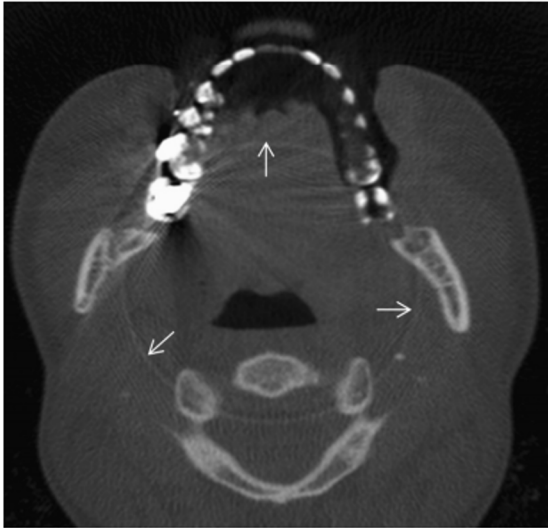

Fig. 7. Ring artifact caused by calibration error.



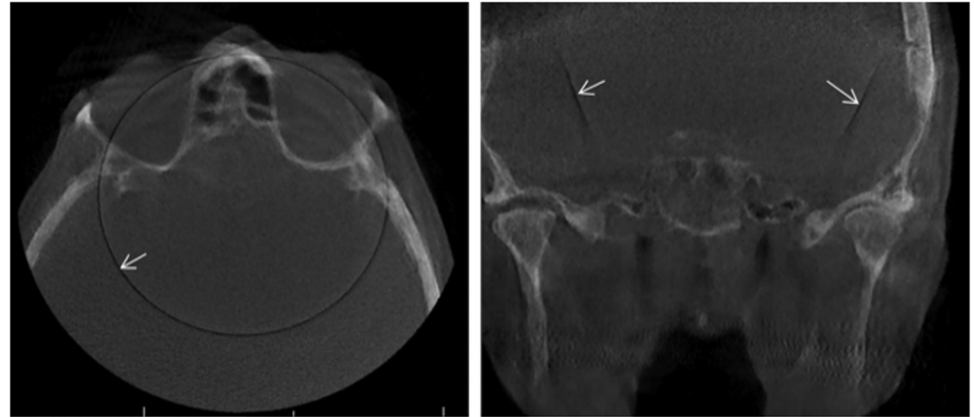

Fig. 8. Ring artifact caused by a dead dixel in the detector.

Image Anomaly



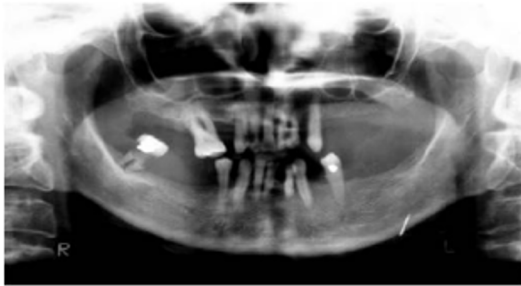

Figure 2. OPG of Case 2 revealing one needle at the left lower border of the body of the mandible.

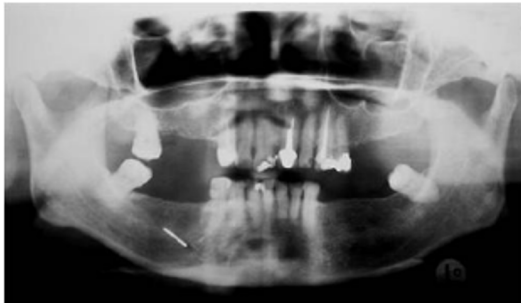

Figure 3. OPG of Case 3 showing one needle superimposed at the right body of the mandible, distal to the left canine.

Open Journal of Stomatology, 2013, 3, 155-162

<http://dx.doi.org/10.4236/ojst.2013.32028> Published Online May 2013 (<http://www.scirp.org/journal/ojst/>)

OJST

Susuk: Charm needles in orofacial soft tissues^{*}

Sathesh Balasundram¹*, Sherrie Chong Mei Yee², P. Shanmuhasuntharam²

¹Department of Oral and Maxillofacial Surgery, Hospital Sultanah Nora Ismail Batu Pahat, Johor, Malaysia

²Department of Oral and Maxillofacial Surgery, University of Malaya, Kuala Lumpur, Malaysia

Email: satbala@yahoo.com

Received 4 April 2013; revised 25 April 2013; accepted 8 May 2013



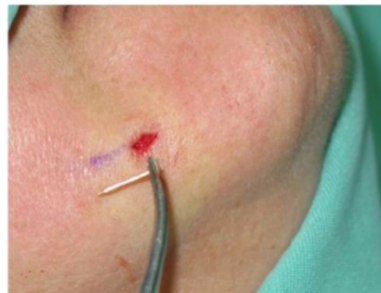

Figure 11. The removed susuk.

3. Medical Image Ai Inpainting

Artificial Neural Network



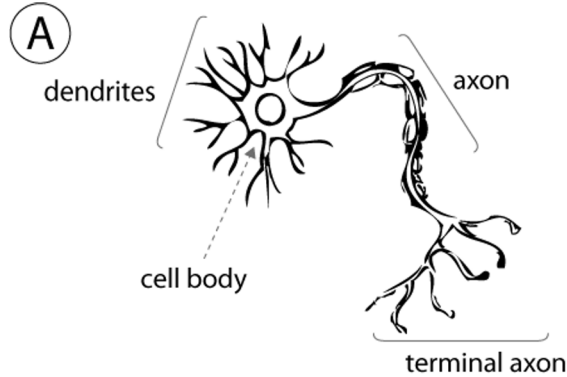

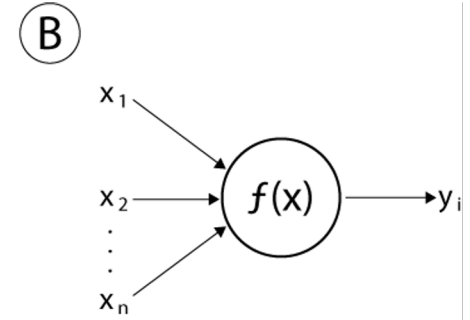

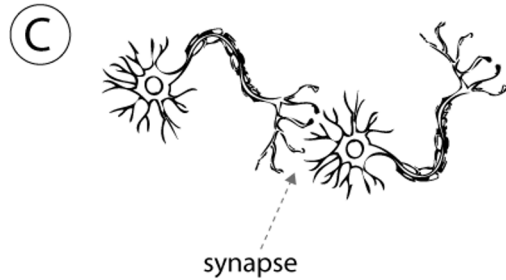

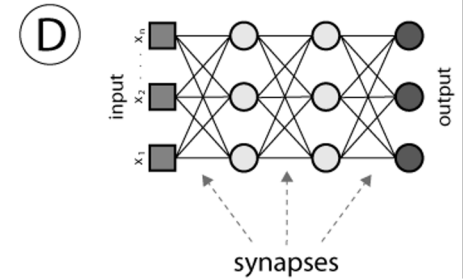

Artificial Neural Network



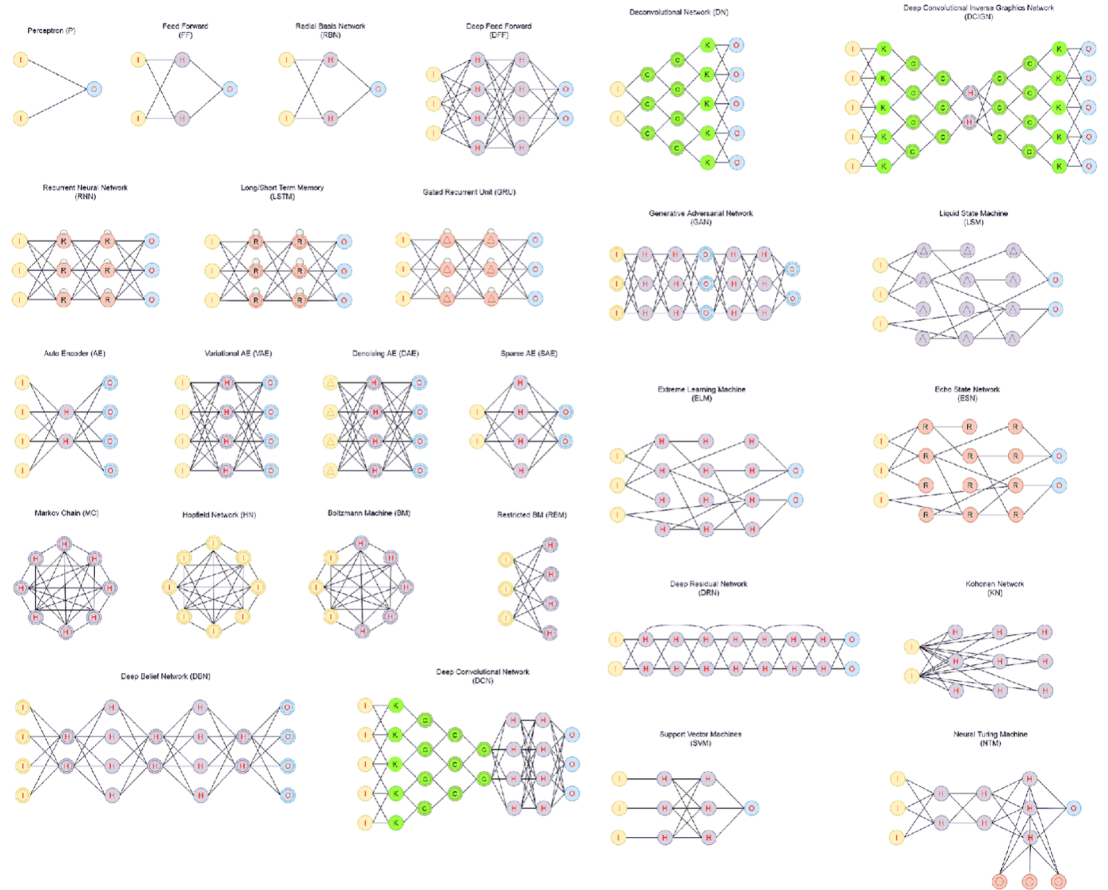

Autoencoder

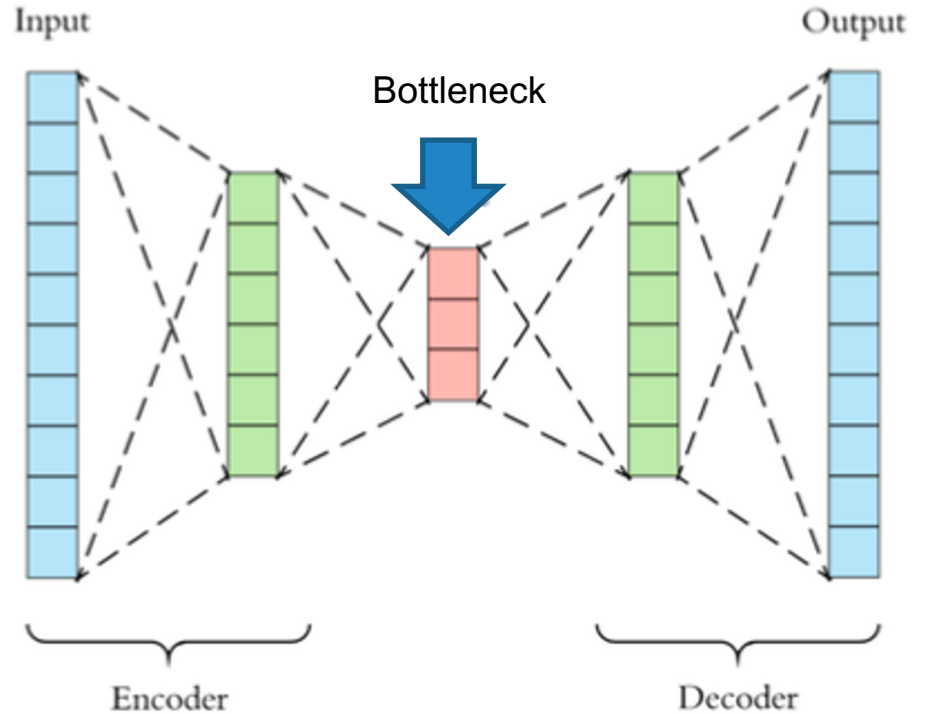

Artifact Correction



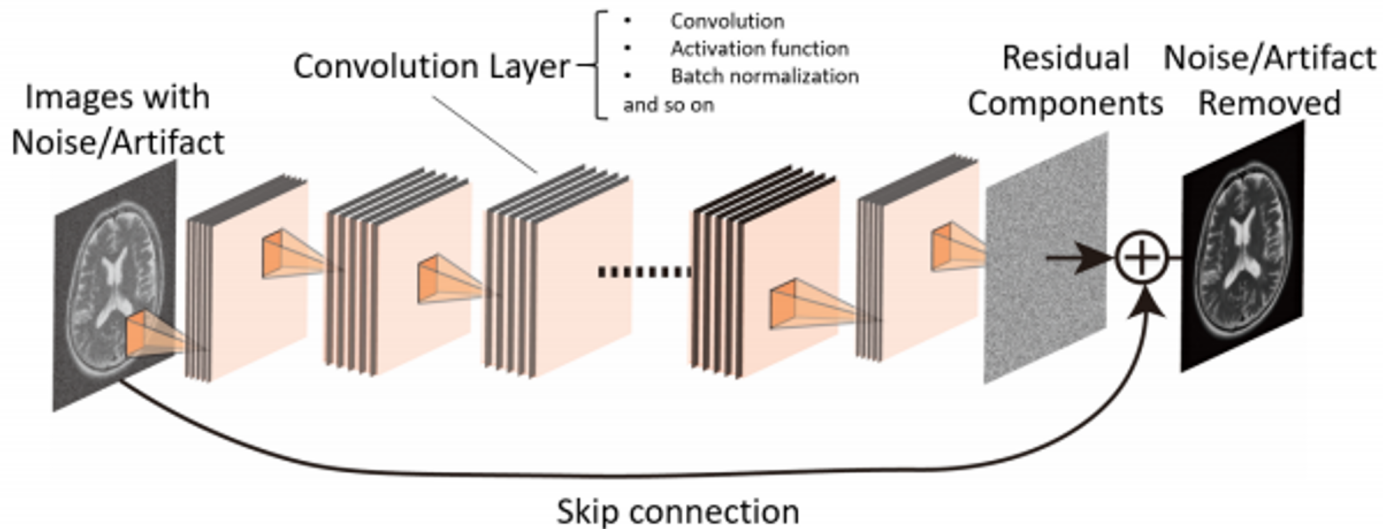

Tamada, D. (2020). Noise and artifact reduction for MRI using deep learning. *arXiv preprint arXiv:2002.12889*.

Artifact Correction



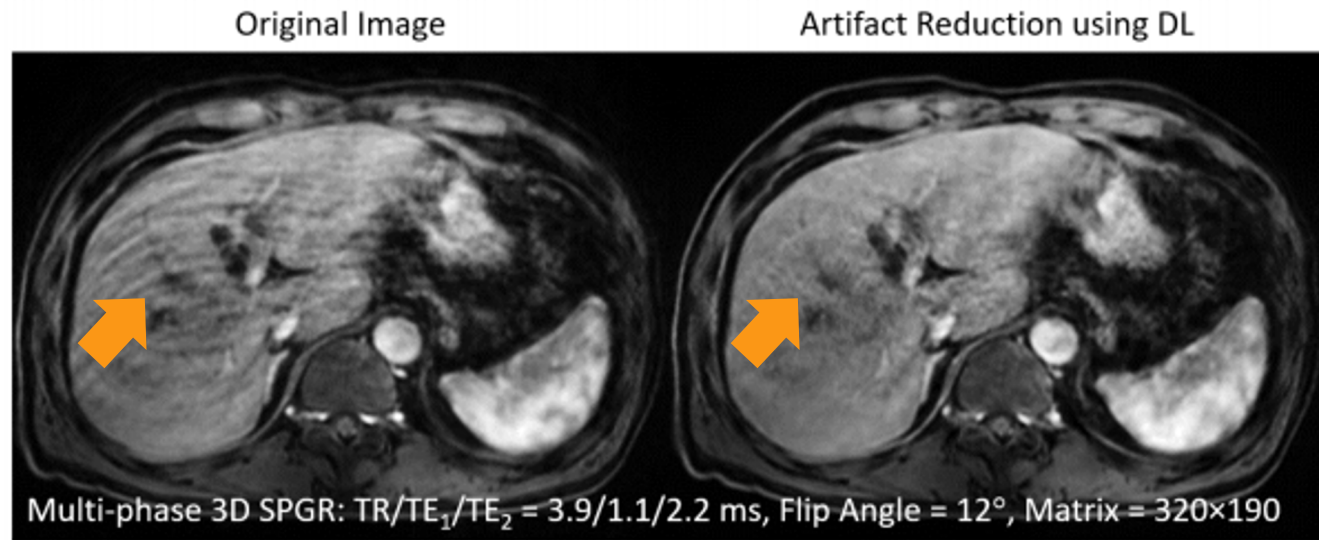

Tamada, D. (2020). Noise and artifact reduction for MRI using deep learning. *arXiv preprint arXiv:2002.12889*.

CBCT Correction

Zhang, Y., & Yu, H. (2018). Convolutional neural network based metal artifact reduction in x-ray computed tomography. *IEEE transactions on medical imaging*, 37(6), 1370-1381.



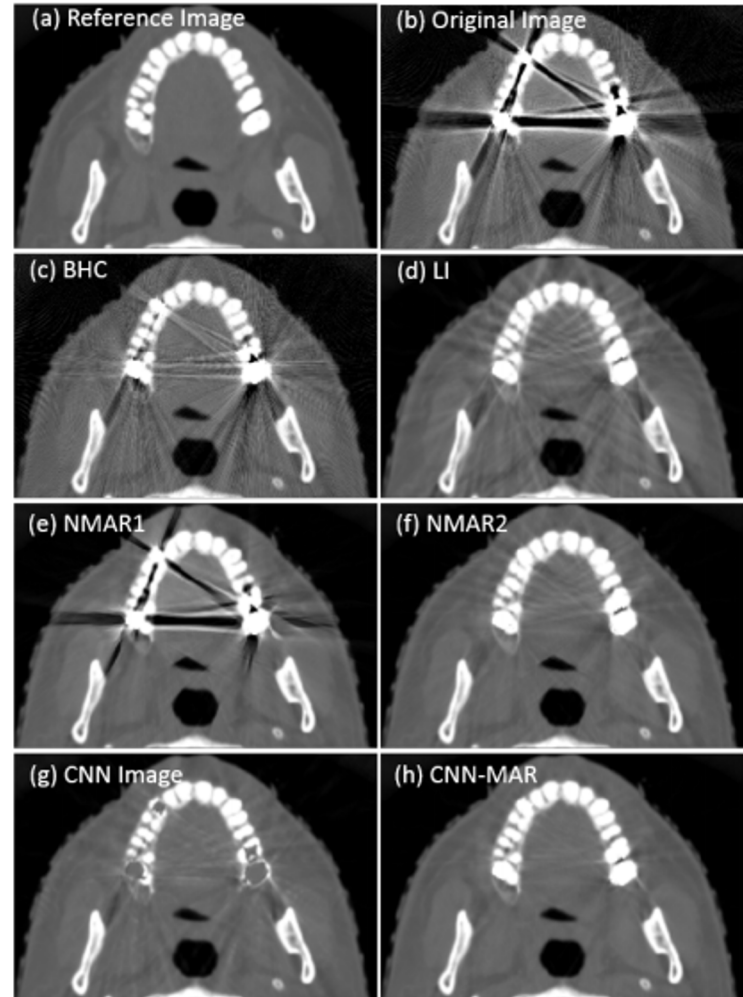

4. The Experiment

The Architectures

Shallow Autoencoder



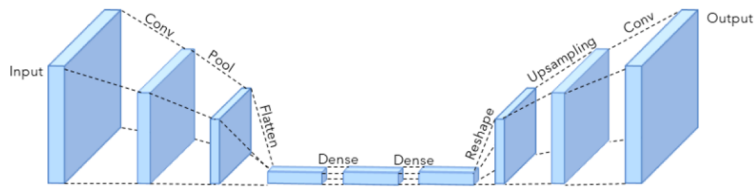

Deep Autoencoder



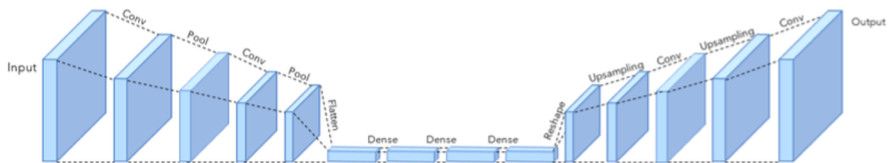

U-Net Autoencoder



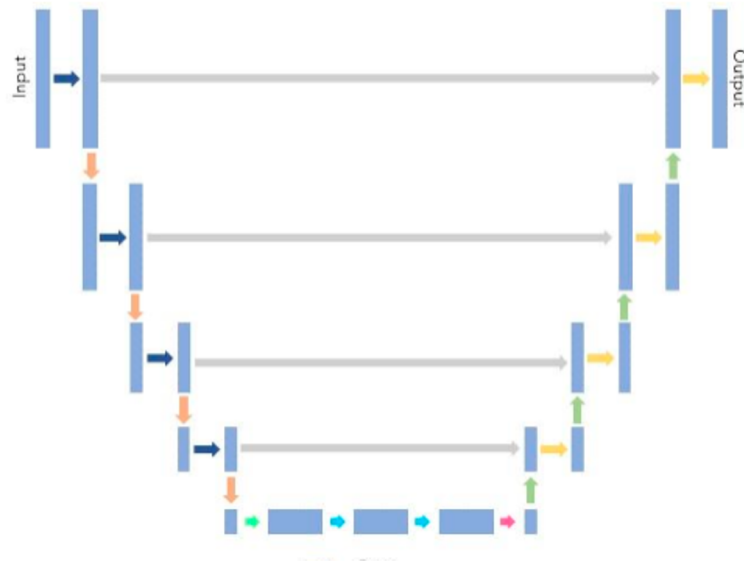

Model Training



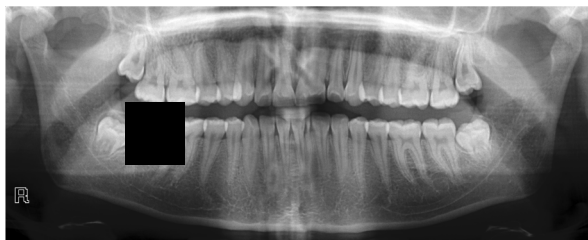

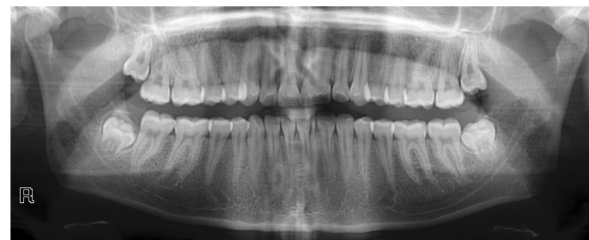

Model Testing



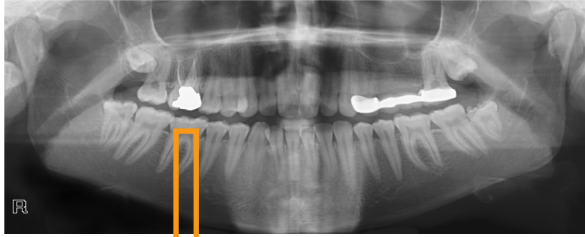

Original Imaging



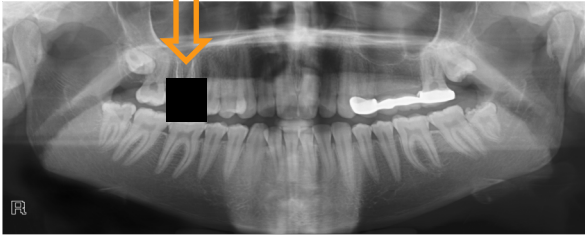

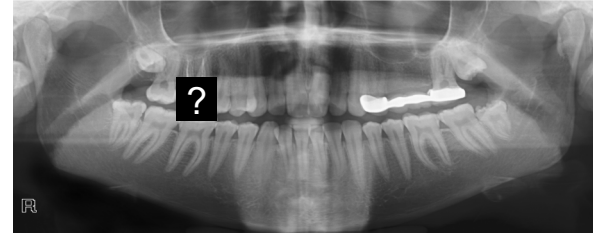

Model Testing



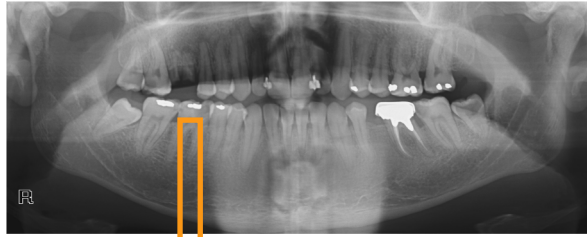

Original Imaging



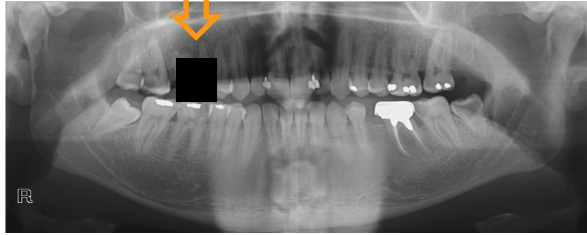

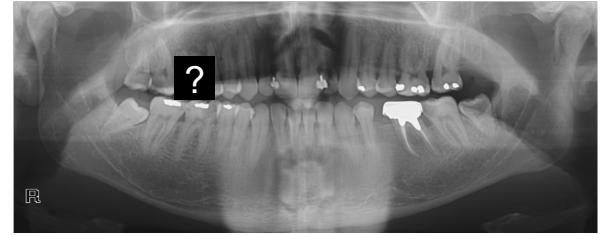

The dataset

- ▶ From Noor Medical Imaging Center, Qom, Iran
- ▶ 116 anonymized panoramic dental imaging
- ▶ 87 Image for training, 29 for testing



[J Med Imaging \(Bellingham\)](#). 2015 Oct; 2(4): 044003.

Published online 2015 Nov 18. doi: [10.1117/1.JMI.2.4.044003](#)

PMCID: PMC4652330

PMID: [26587551](#)

Automatic segmentation of mandible in panoramic x-ray

[Amir Hossein Abdi](#),^a [Shohreh Kasaei](#),^{a,*} and [Mojdeh Mehdizadeh](#)^b

5. Result

Qualitative



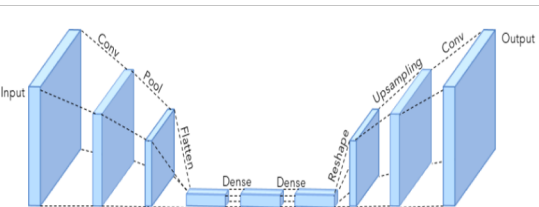

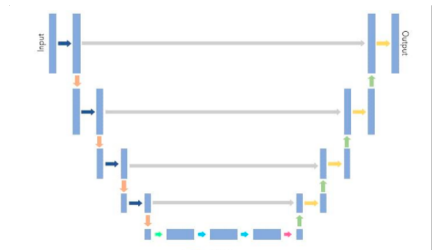

Input



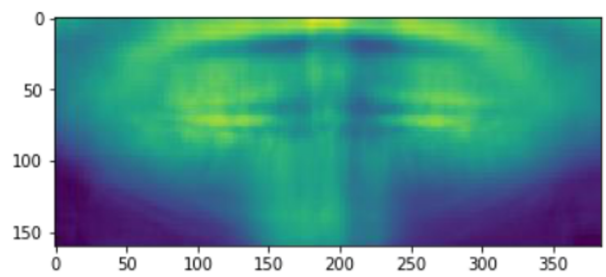

Shallow Conv-AutoE



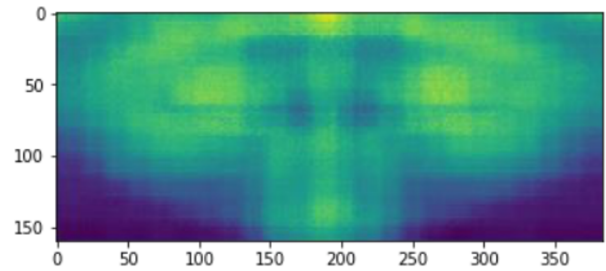

Deep Conv-AutoE



U-Net AutoE

Nizam, S. (2021), Correction of Dental Cone Beam CT Artifact via Artificial Neural Network Inpainting Model, IIUM, Malaysia

U-Net Black-Box

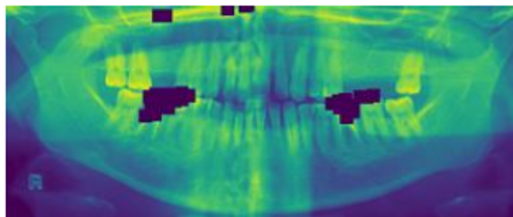

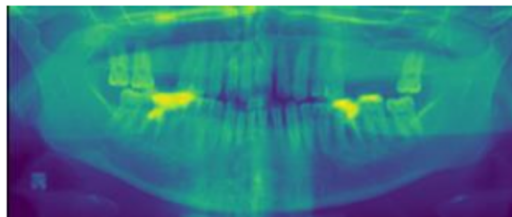

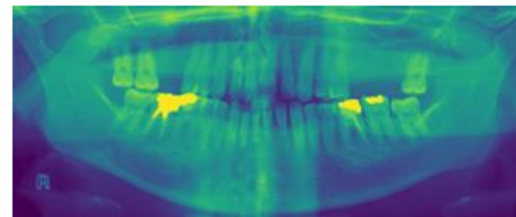

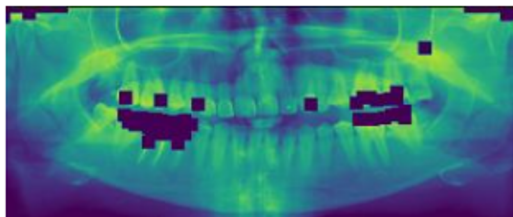

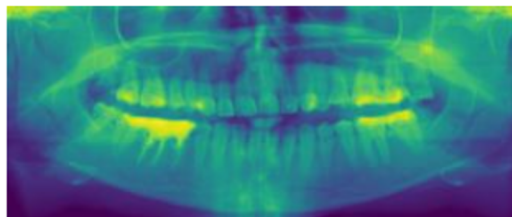

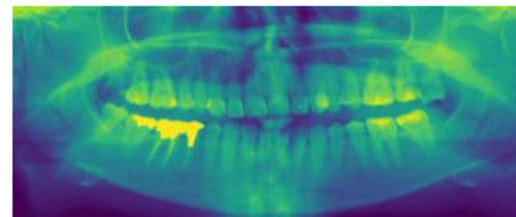

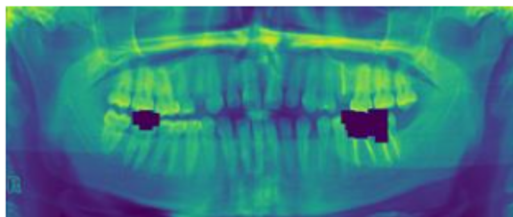

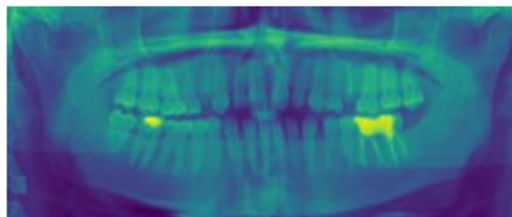

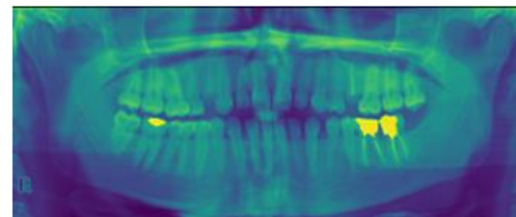

Models	MSE	SSIM
Shallow ConvAe	0.0100	0.6900
Deep ConvAe	0.0166	0.6405
U-net	0.0003	0.9850
U-net (black-box)	0.0010	0.9798

Limitations



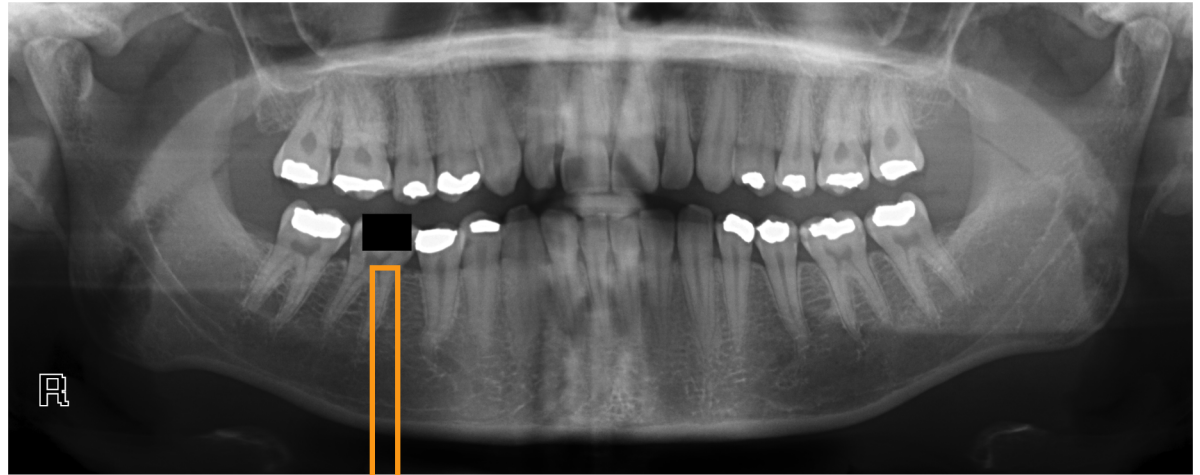

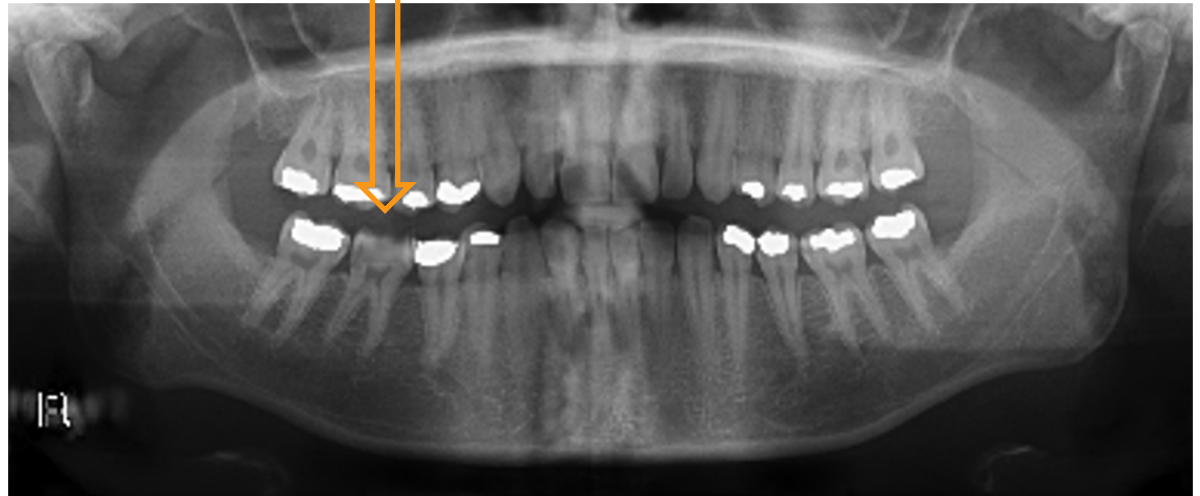

Limitations



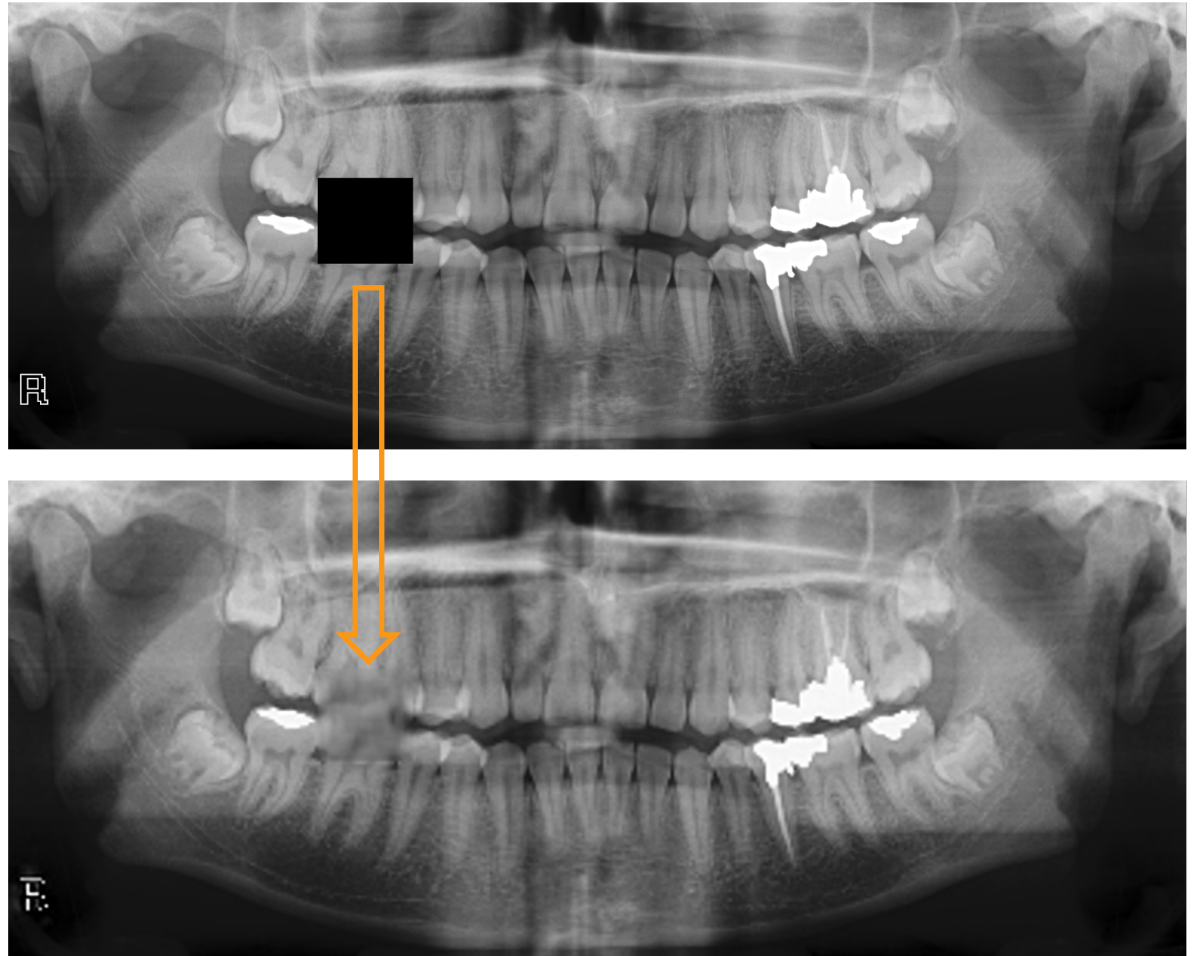

Limitations



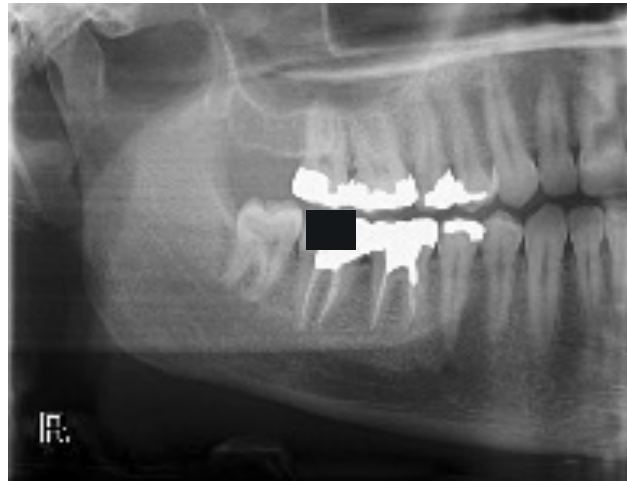

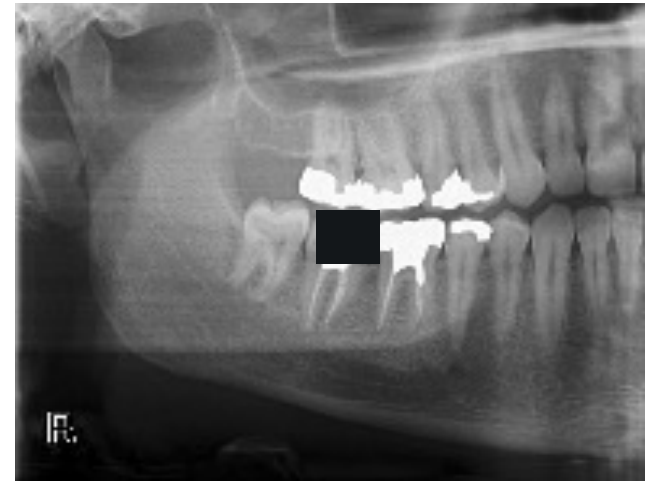

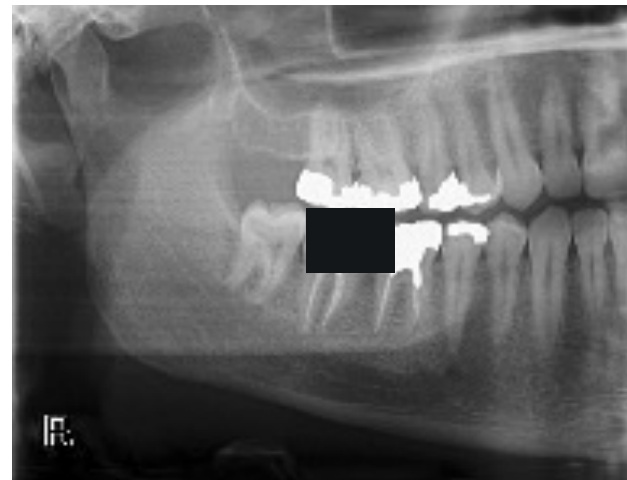

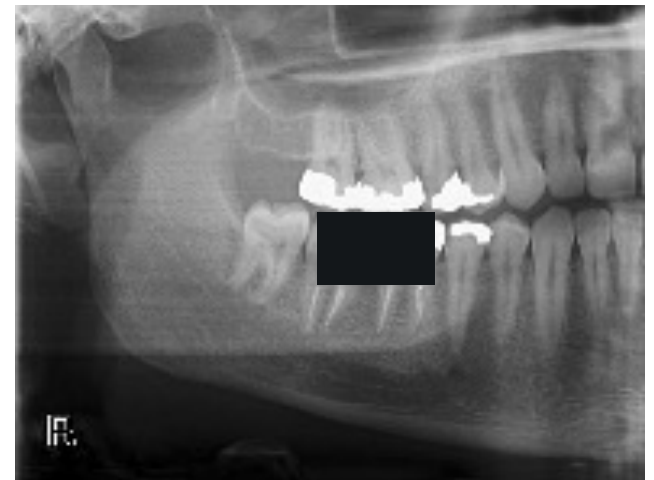

Limitations



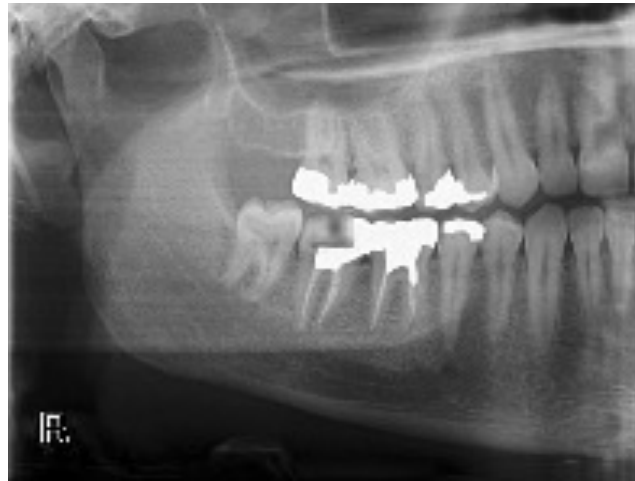

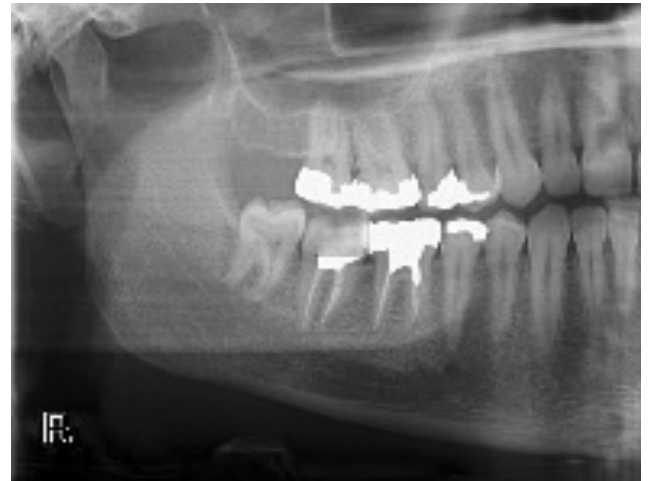

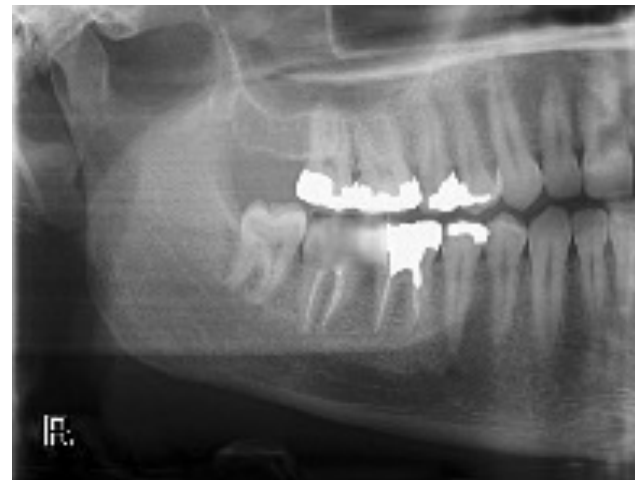

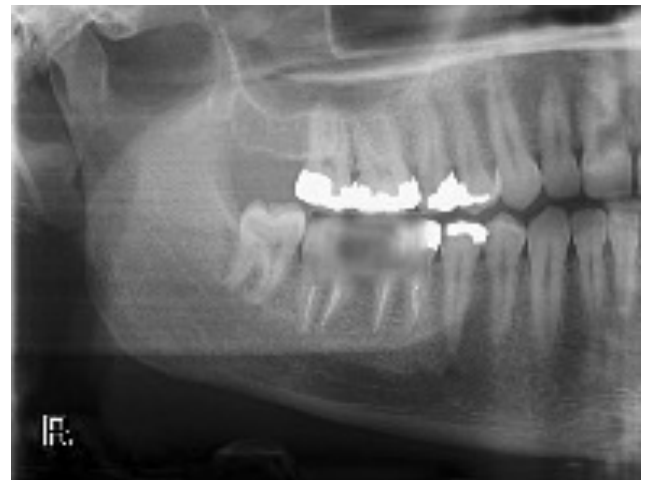

Missing Tooth



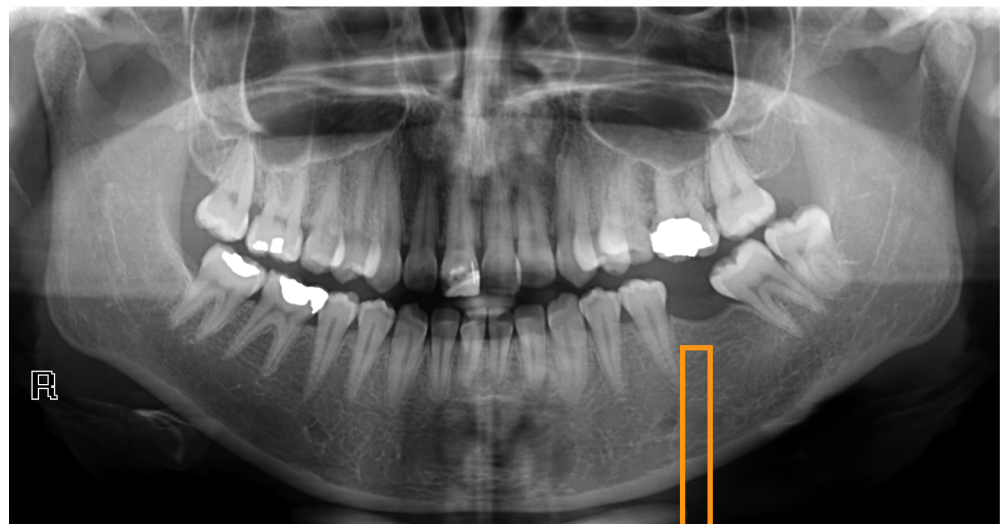

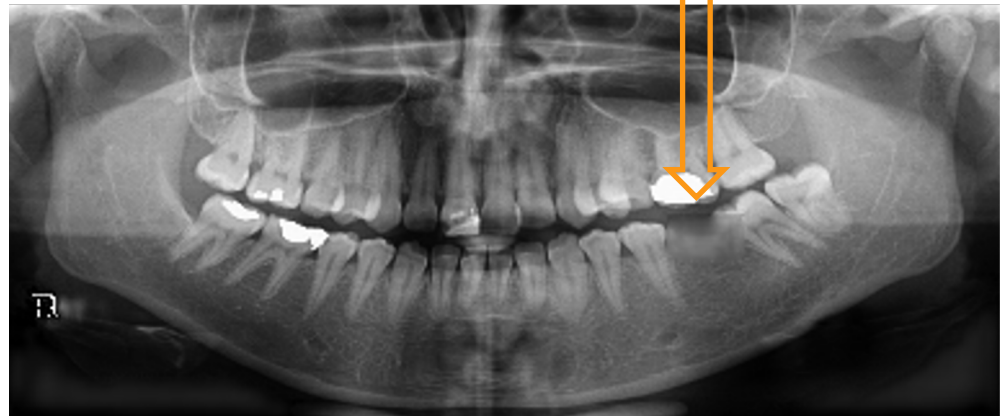

Missing Tooth





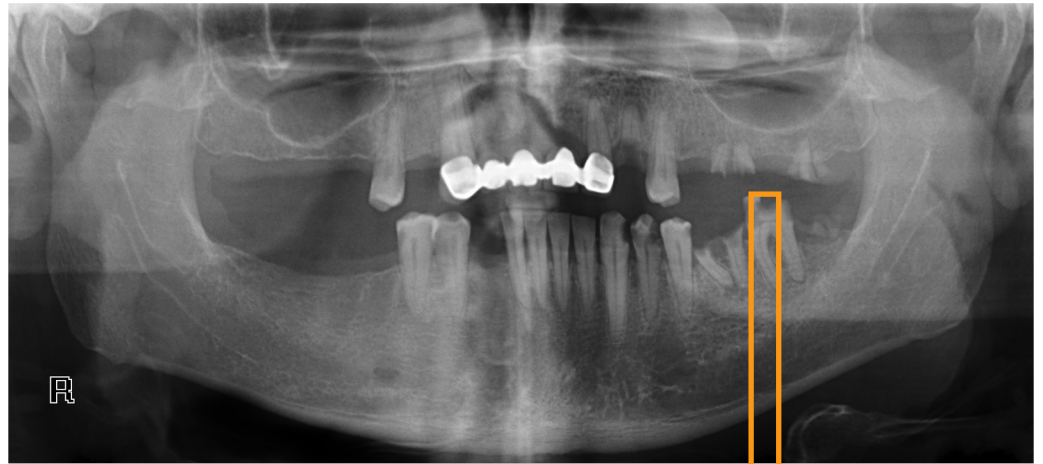

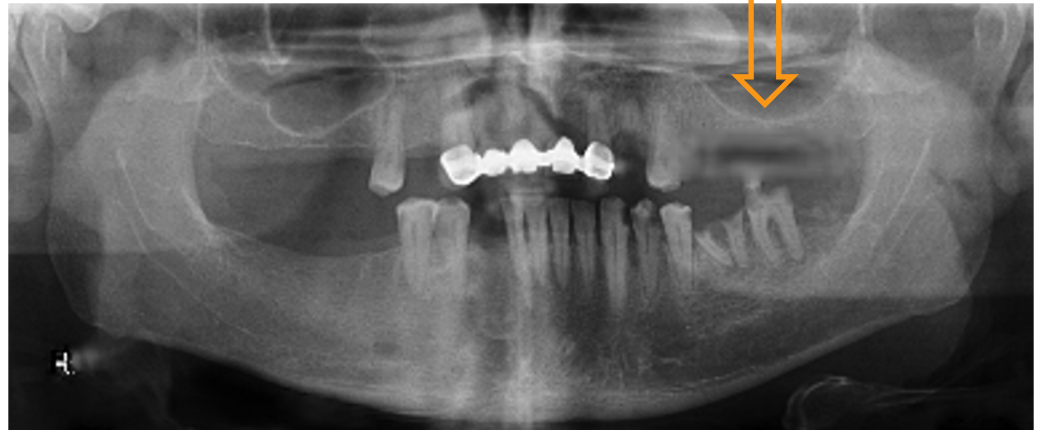

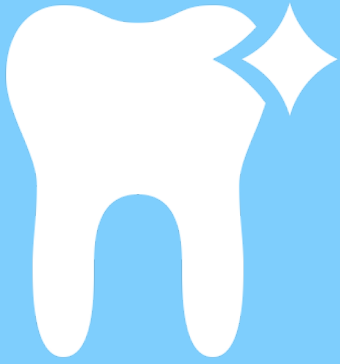

Conclusion

1.

The outcomes showed that U-net model has the best performance in image reconstruction among the models. As this model benefits from the residual layer that overcome the vanishing gradient problem occurs in deep neural network.

2.

However the model performance is limited by how large the correction box is. The bigger the correction box, the worse its performance become.



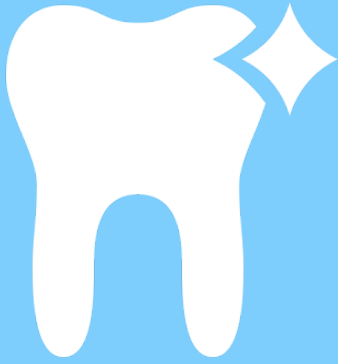

Thank You & Q-A