

Valsartan induced exanthematous macular skin lesions

Mohammad, C.M.¹, Shahidah, C.A.^{1*}, Nurul, H.A.¹, Arifin, S.R.M.², Salman, A.³

¹Kulliyyah of Medicine, International Islamic University Malaysia, Indera Mahkota Campus, Pahang, Malaysia

²Kulliyyah of Nursing, International Islamic University Malaysia, Indera Mahkota Campus, Pahang, Malaysia

³Faculty of Medicine, Universiti Sultan Zainal Abidin, Kuala Terengganu, Terengganu, Malaysia.

Corresponding author: *shahidahhadi@iium.edu.my

ABSTRACT

Valsartan is one of the antihypertensive agents under angiotensin II receptor blocker (ARB) group that commonly used in treating hypertensive patient with underlying heart failure, chronic kidney disease and angiotensin converting enzyme inhibitor (ACE-i) drug's intolerance. We report a case of Valsartan induced exanthematous macular skin lesions. This case illustrates a rare adverse cutaneous effect of Valsartan with skin manifestation that mimicking other common skin diseases. Clinicians should consider Valsartan as one of the triggering factors for exanthematous skin manifestation.

Keywords: Valsartan, angiotensin II receptor blocker, exanthema

Correspondence:

Shahidah, C.A

¹Kulliyyah of Medicine, International Islamic University Malaysia, Indera Mahkota Campus, Pahang, Malaysia

Corresponding author: *shahidahhadi@iium.edu.my

INTRODUCTION

Valsartan is one of the common angiotensin II receptor blocker (ARB) that typically used in the treatment of hypertension, heart failure and chronic kidney disease (CKD). In certain circumstances, it is used as an alternate in patients who are intolerant to angiotensin converting enzyme inhibitors (ACE-i) ¹. It selectively blocks angiotensin 1 receptor and hence it prevents the action of angiotensin II, a potent vasoconstrictor¹. In the limited number of case report, there is a rare event of Valsartan-related cutaneous side effects manifestation^{2,3,4}. This case report highlighted the rare skin manifestation related to Valsartan prescribed to control hypertension.

CASE REPORT

A 45-year-old man with underlying chronic hypertension for one year and on daily Exforge® (Amlodipine 10mg and Valsartan 160mg) presented with gradual onset of generalised bilateral hyperpigmented skin lesions from both feet upwards in the past eight months. He visited many clinicians for his skin lesions and was treated as an eczema, yet the lesions were getting worse. He also was prescribed with oral antifungal but there is no improvement. The skin lesions that he had were non-itchy, spreading from feet to upwards until both knees. There was no personal or family history of atopy. There was no history of food or drug allergy.

On examination, he was well and afebrile. His blood pressure was 132/82 mmHg, and his pulse rate was 76 beats per minute. His lower limb examination showed diffuse dry scaly mild erythematous macules symmetrically involving mainly the dorsal aspect of both legs. His blood investigations indicated normal findings.

For further management, he was referred to dermatology department at general hospital. Dermatologist diagnosed his conditions as skin eruption towards Valsartan. Therefore, Valsartan was stopped, and the prescription of Amlodipine was continued. Not later after that, his skin lesion gradually improved, and the blood pressure was well controlled upon the prescription of Bisoprolol.



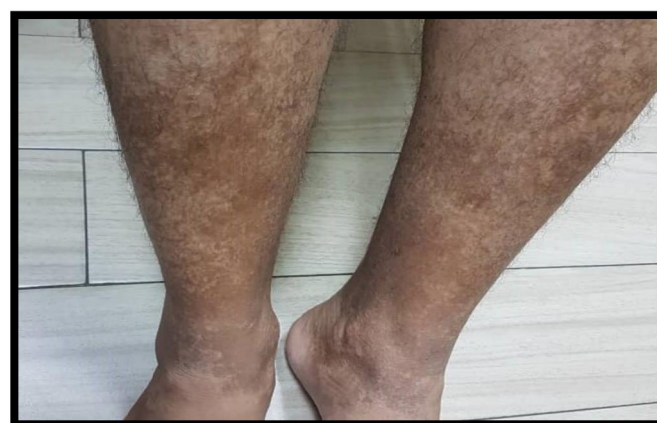

Figure 1. Image of exanthematous macular skin lesions of both legs.

DISCUSSION

Angiotensin II receptor blocker (ARB) is an antihypertensive agent that specially design to block angiotensin II receptors ¹. It has cardioprotective and renoprotective effects ¹. Valsartan is one of the important angiotensin II receptor blocker (ARB), indicated for the treatment of hypertension ¹.

Previous case reports described that Valsartan was associated with various medical conditions and adverse events including dizziness, headache, dry cough, acute interstitial nephritis, hypoglycemic attack, malignant melanoma and psychiatric symptoms ^{1,5-8}. However, only limited cases reported Valsartan related with cutaneous side effects ^{2,3,4}. There are a few studies reported the cutaneous side effects of other ARBs such as Olmesartan, Irbesartan and Losartan ^{4,9-12}. Clinicians should be aware of the cutaneous side effects of this commonly used agent.

CONCLUSIONS

Many antihypertensive drugs from beta blockers, calcium channel blockers, diuretics and angiotensin-converting enzyme inhibitors (ACE-I) groups have been linked to adverse cutaneous effects ¹. However, only limited cases stated that ARB specifically Valsartan related with skin manifestation side effects. Valsartan that commonly used in treating hypertensive's patient should be addressed as one of the triggering factors for exanthematous skin manifestation.

1. Guidelines CP. Management of Hypertension (5th Edition). Vol. 18. Ministry of Health Malaysia; 2018.
2. Gencoglan G, Ceylan C, Kazandi AC. Linear lichenoid drug eruption induced by valsartan. *Clin Exp Dermatol* 2009;34: e334–e335
3. Frye CB, Pettigrew TJ. Angioedema and photosensitive rash induced by valsartan. *Pharmacotherapy* 1998; 18:866–868.
4. Femiano F. Mucocutaneous bullous pemphigoid induced by valsartan. A clinical case. *Minerva Stomatol* 2003; 52:187–190
5. Wooster J, Cook EA, Shipman D. Psychiatric Manifestations with Sacubitril/Valsartan: A Case Report. *J Pharm Pract.* 2020;33(4):553-557.
6. Chen T, Xu PC, Hu SY, et al. Severe acute interstitial nephritis induced by valsartan: A case report. *Medicine (Baltimore).* 2019;98(6): e14428.
7. Tchernev G, Temelkova I. Valsartan Induced Melanoma?! First Description in Medical Literature! Open Access Maced J Med Sci. 2018 Dec 18;6(12):2378-2380.
8. Barry AR. Severe Hypoglycemia in a Patient with Type 1 Diabetes Mellitus Recently Started on Sacubitril/Valsartan: A Case Report. *CJC Open.* 2020;2(3):176-178.
9. Gino AV, Nicoletta C, Valeria C, Clara DS. Eczematous reactions due to angiotensin-converting enzyme inhibitors or angiotensin II receptor blockers. *Immunopharmacology and immunotoxicology* 2013; 35(3): 447–450
10. F. Pfab, G. I. Athanasiadis, A. Kollmar, J. Ring, M. Ollert. Lichenoid drug eruption due to an antihypertensive drug containing Irbesartan and hydrochlorothiazide, *Allergy* 2006; 61:786–787.
11. Bhushan A, Ved Bushan ST. Olmesartan: Induced maculopapular rash. *Indian J Pharmacol* 2013; 45:199-200.
12. Ryan Haddad AM, Scholer SG. Possible losartan-induced rash. *Am J Health-Syst Pharm* Vol 54 Jun 1, 1997.