



Document details

< Back to results | 1 of 1

[Export](#)
[Download](#)
[Print](#)
[E-mail](#)
[Save to PDF](#)
[Add to List](#)
[More... >](#)

Malaysian Journal of Pathology
Volume 41, Issue 2, August 2019, Pages 223-227

Disseminated histoplasmosis mimicking an acute appendicitis (Article)

Marsilla, M.M.^a , Khairunisa, A.A.^b, Azyani, Y.^b, Petrick, P.^a 

^aInfectious Disease Unit, Department of Internal Medicine, Hospital Canselor Tuanku Muhriz, Pusat Perubatan Universiti Kebangsaan Malaysia, Malaysia

^bHistopathology Unit, Department of Pathology, Hospital Canselor Tuanku Muhriz, Pusat Perubatan Universiti Kebangsaan Malaysia, Malaysia

Abstract

[View references \(11\)](#)

Introduction: Histoplasmosis can present in a myriad of clinical manifestations, which often makes its diagnosis difficult and occasionally, deceptive. **Case Report:** We describe a case of a 33 years old gentleman who was clinically diagnosed as acute appendicitis at initial presentation in view of a one-week history of fever, right lower quadrant abdominal pain- and guarding at right iliac fossa. He had thrombocytopenia and lymphopenia on presentation. Mesenteric lymphadenitis and small bowel lesion were found intraoperatively, which was respectively biopsied and resected. Histopathological result confirms disseminated histoplasmosis. Retroviral screen was positive. He was treated with amphotericin B for one week, subsequently switched to oral itraconazole, followed by initiation of highly active antiretroviral therapy (HAART). **Discussion:** This case illustrates the various nature of histoplasmosis presentation. A high index of suspicion is needed to clinch the diagnosis and subsequently institute prompt treatment as disseminated disease can be fatal if left untreated in an immunosuppressed host. © 2019, Malaysian Society of Pathologists. All rights reserved.

SciVal Topic Prominence ⓘ

Topic: Histoplasmosis | Histoplasma | Pulmonary histoplasmosis

Prominence percentile: 85.238 ⓘ

Chemistry database information ⓘ

Substances



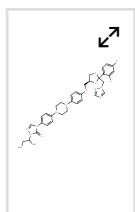

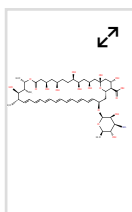

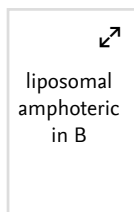

Author keywords

Disseminated Histoplasmosis Gastrointestinal Histoplasmosis Histoplasma capsulatum

Indexed keywords

EMTREE drug terms:

albumin

amphotericin B

efavirenz plus emtricitabine plus tenofovir disoproxil

itraconazole

lactate dehydrogenase

[Metrics ⓘ](#)
[View all metrics >](#)


PlumX Metrics

Usage, Captures, Mentions,
Social Media and Citations
beyond Scopus.

Cited by 0 documents

Inform me when this document
is cited in Scopus:

[Set citation alert >](#)
[Set citation feed >](#)

Related documents

Human T Lymphotropic virus-1
associated gastrointestinal
histoplasmosis in Peru

Canelo-Aybar, C. , Cuadra-
Urteaga, J. , Atencia, F.
(2011) *Journal of Infection in
Developing Countries*

Histoplasmosis of bilateral
adrenal masses and
submandibular
lymphadenopathy: Other
diagnosis besides malignancy
and tuberculosis

Salim, N.A. , Tanzil, I. , Permata,
M.
(2019) *Journal of Physics:
Conference Series*

A case of gastrointestinal
histoplasmosis with esophageal
involvement

Finniss, M. , Lewis, P. , Myers, J.
(2019) *Clinical Journal of
Gastroenterology*

[View all related documents based
on references](#)

[Find more related documents in
Scopus based on:](#)

[Authors >](#) [Keywords >](#)

EMTREE drug terms:

albumin

amphotericin B

efavirenz plus emtricitabine plus tenofovir disoproxil

itraconazole

lactate dehydrogenase

NEW! Discover chemical substances in Scopus. Scroll down!

Do you want more chemistry data in Scopus? Take our 3 min survey



EMTREE medical terms:

abdominal pain abdominal tenderness acute appendicitis adult appendectomy
Article blood cell count body temperature body weight loss case report
CD4 lymphocyte count clinical article computer assisted tomography diagnostic error
disease duration drug substitution drug withdrawal echography
erythrocyte sedimentation rate fever highly active antiretroviral therapy histopathology
histoplasmosis hospital admission hospital discharge human
Human immunodeficiency virus infected patient Human immunodeficiency virus infection
human tissue hypoalbuminemia intestine biopsy intraoperative period
iron deficiency anemia lactate dehydrogenase blood level laparoscopic surgery laparotomy
loss of appetite lymph node biopsy lymphadenopathy lymphocytopenia male
medical history mesenteric lymphadenitis mesentery lymph node physical examination
platelet count retrovirus infection small intestine disease small intestine resection
tachycardia thorax radiography thrombocytopenia treatment duration unprotected sex
virus detection virus load

Chemicals and CAS Registry Numbers:

amphotericin B, 1397-89-3, 30652-87-0; itraconazole, 84625-61-6; lactate dehydrogenase, 9001-60-9

ISSN: 01268635

Source Type: Journal

Original language: English




PubMed ID: 31427560

Document Type: Article

Publisher: Malaysian Society of Pathologists

References (11)

[View in search results format >](#)

☐ All [Export](#)  [Print](#)  [E-mail](#)  [Save to PDF](#) [Create bibliography](#)

- ☐ 1 Pervez, M.M., Cobb, B., Matin, N., Shahrin, L., Ford, E.R., Pietroni, M.
Disseminated histoplasmosis in a patient with advanced HIV disease-lessons learnt from Bangladesh ([Open Access](#))

(2010) *Journal of Health, Population and Nutrition*, 28 (3), pp. 305-307. Cited 11 times.

http://www.icddrb.org/uploads/originaluploads/JHPN-283_CaseStudy.pdf

doi: 10.3329/jhpn.v28i3.5561

[View at Publisher](#)

- ☐ 2 Tyagi, R., Kaur, A., Selhi, P.K., Puri, H.K., Sood, N.
Dis-seminated Histoplasmosis: A Fatal Opportunistic Infection in Disguise
(2016) *J Lab Physicians*, 8, pp. 129-131. Cited 3 times.

- ☐ 3 Knox, K.S., Hage, C.A.
Histoplasmosis

(2010) *Proceedings of the American Thoracic Society*, 7 (3), pp. 169-172. Cited 61 times.

<http://pats.atsjournals.org/cgi/reprint/7/3/169>

doi: 10.1513/pats.200907-069AL

[View at Publisher](#)

- ☐ 4 Hagan, T.
The Discovery and Naming of Histo-plasmosis: Samuel Taylor Darling
Available from
www.antimicrobe.org

NEW! Discover chemical substances in Scopus. Scroll down!

Do you want more chemistry data in Scopus? Take our 3 min survey



- ☐ 5 Xiong, X.-F., Fan, L.-L., Kang, M., Wei, J., Cheng, D.-Y.
Disseminated histoplasmosis: A rare clinical phenotype with difficult diagnosis
([Open Access](#))

(2017) *Respirology Case Reports*, 5 (3), art. no. e00220. Cited 2 times.
[http://onlinelibrary.wiley.com/journal/10.1002/\(ISSN\)2051-3380](http://onlinelibrary.wiley.com/journal/10.1002/(ISSN)2051-3380)
doi: 10.1002/rcr2.220

[View at Publisher](#)

- ☐ 6 Psarros, G., Kauffman, C.A.
Colonic histoplasmosis: A difficult diagnostic problem

(2007) *Gastroenterology and Hepatology*, 3 (6), pp. 461-463. Cited 5 times.

- ☐ 7 Gumbs, M.A., Girishkumar, H., Yousuf, A., Levy, L., Patel, M., Narasimha, V.
Histoplasmosis of the small bowel in patients with AIDS ([Open Access](#))

(2000) *Postgraduate Medical Journal*, 76 (896), pp. 367-369. Cited 13 times.
doi: 10.1136/pmj.76.896.367

[View at Publisher](#)

- ☐ 8 Kahi, C.J., Wheat, L.J., Allen, S.D., Sarosi, G.A.
Gastrointestinal histoplasmosis

(2005) *American Journal of Gastroenterology*, 100 (1), pp. 220-231. Cited 85 times.
doi: 10.1111/j.1572-0241.2005.40823.x

[View at Publisher](#)

- ☐ 9 Zhu, L.L., Zhang, W., Yang, L., Guo, T., Su, C., Yang, J.
(2014) *Disseminated Histoplasmosis: Intestinal Multiple Ulcers without Gastrointestinal Symptoms in an Immune Competent Adult J Cytol Histol*, 5, p. 231. Cited 2 times.

- ☐ 10 RAFTERY, A., TRAFAS, P.C., McCLURE, R.D.
Histoplasmosis; a common cause of appendicitis and mesenteric adenitis.

(1950) *Annals of surgery*, 132 (4), pp. 720-728. Cited 8 times.
doi: 10.1097/00000658-195010000-00010

[View at Publisher](#)

- ☐ 11 Wheat, L.J., Freifeld, A.G., Kleiman, M.B., Baddley, J.W., McKinsey, D.S., Loyd, J.E., Kauffman, C.A.
Clinical practice guidelines for the management of patients with histoplasmosis: 2007 Update by the Infectious Diseases Society of America ([Open Access](#))

(2007) *Clinical Infectious Diseases*, 45 (7), pp. 807-825. Cited 665 times.
doi: 10.1086/521259

[View at Publisher](#)

 Marsilla, M.M.; Infectious Disease Unit, Department of Internal Medicine, Hospital Canselor Tuanku Muhriz, Pusat Perubatan Universiti Kebangsaan Malaysia, Jalan Yaacob Latif, Bandar Tun Razak, Batu 9, Cheras, Kuala Lumpur, Malaysia; email:marsillamarzkie@gmail.com

© Copyright 2019 Elsevier B.V., All rights reserved.

ELSEVIER[Terms and conditions ↗](#) [Privacy policy ↗](#)

Copyright © Elsevier B.V. All rights reserved. Scopus® is a registered trademark of Elsevier B.V.

We use cookies to help provide and enhance our service and tailor content. By continuing, you agree to the use of cookies.

The RELX logo consists of a stylized orange 'R' icon followed by the letters 'RELX' in a bold, black, sans-serif font.

NEW! Discover chemical substances in Scopus. Scroll down!

Do you want more chemistry data in Scopus? Take our 3 min survey

