

45th MALAYSIAN ORTHOPAEDIC
ASSOCIATION
ANNUAL SCIENTIFIC MEETING
2015



Date:

Pre-Conference Day

21st May 2015

Conference Days

22nd to 24th May 2015

Venue : Shangri-La Hotel, Kuala Lumpur



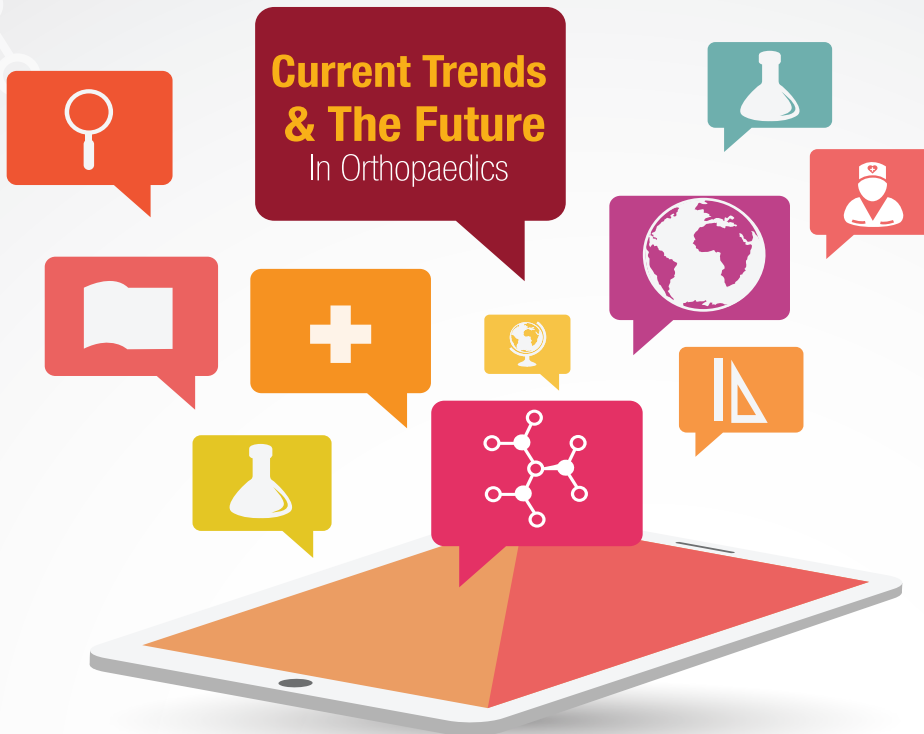

Supported by:

Super Platinum Sponsor

Johnson & Johnson

Platinum Sponsor



Gold Sponsor



INDEX

PAGE NO.	DESCRIPTION
2	Subspecialty Interest Group Meetings
4	Malaysian Orthopaedic Association Office Bearers 45th Malaysian Orthopaedic Association Annual Scientific Meeting 2015 Organising Committee
5	Welcome Message from President of Malaysian Orthopaedic Association and Organising Chairperson of 45th Malaysian Orthopaedic Association Annual Scientific Meeting 2015
6	Opening Ceremony Programme
7	Message From Director General of Health Malaysia
9	23rd Malaysian Orthopaedic Association Keynote Lecture
10	International Faculty
11	National Faculty
12	Venue Layout and Programme Overview
16	Pre-conference Workshop
18	Scientific Programme – Day 1
25	Scientific Programme – Day 2
30	Scientific Programme – Day 3
38	Poster Presentation
58	Exhibitor Booth Layout and Acknowledgement
61	Meeting Information

POSTER PRESENTATION

Spine

Poster ID	Poster
PS01A	Management Of Crankshaft Phenomenon In A Congenital Scoliosis Patient : A Case Report Faruk NA , Ahmad MH, Khoo EH, Wong CC
PS01B	18F-NaF Pet-CT A Clinical Diagnostic Tool For High Bone Stress In The Lower Lumbar Spine Toor A, Fernandez J , Yeung S, Liu A, Zhang J, Shim V, Besier T, Munro J, Robertson P, Deib G
PS01C	Extensive Arterial Thrombosis, Rare Complication Of Body Cast Chin HK , Tiong KL, Amir M, Tan WH, Prem G, Siva P
PS01D	Late Presentation Of Superior Mesenteric Artery Syndrome Following Scoliosis Surgery. East Malaysia Experience: A Case Report Embun D , Tan BB, Teo YY, Wong CC
PS02A	Percutaneous Endoscopic Disectomy, Nucleoplasty And Annuloplasty With Radiofrequency In Management Of Painful Herniated Intervertebral Disc Lim KK , Avthar S, Ngiam CJ, Tan HP, Kulappan G
PS02B	Aggressive Vertebral Hemangioma In Paediatric Spine With Cord Compression-A Case Report Ed SK, Dzulkharnain A , Manmohan S, Goh JH, Nor Azlin ZA, Fazir M
PS02C	Intra-Operative Implant Waste In Paediatric Deformity Surgery Chariditis C, Ed SK , Khai SL

Poster ID	Poster
PS02D	Post-Traumatic Rotatory Atlantoaxial Subluxation In A Child: A Case Report Faisal Amir SM , Ahmad Tajudin A
PS03A	Analysis Of Operative Time Of Spinal Surgery With Risk Of Infection Goh BH , See LP, Sharmini S, Zakhiri MR, Manmohan S, Goh JH, Dzulkarnain A, Norazlin ZA, Fazir M
PS03B	Treatment Of Congenital Spondyloptosis In A 7 Year Old Child Ayob KA , Ariffin MH, Zahari AN, Abdullah S, Rhani SA, Zuki Z
PS03C	Is There A Safe Platelet Count For Lumbar Puncture? A Case Report Of Cauda Equina Syndrome. Khoo SS , Kwan MK, Chan CYW, Chiu CK, Lee CK
PS03D	Treating Spine Related Surgeries With Gentamicin Impregnated Sponges Kularaj S , Firdaus Z, Thirumurugan K, Rajesh R, Mathavan G, Bernatt MD, Rauf A
PS04A	Surgery For Severe Idiopathic Scoliosis Using Three Rods System Shukry MI , Sabri AO, Joehaimey J, Zakaria Y, Ariff MS
PS04B	Clinical Outcomes Following Cervical Laminoplasty For Patients With Cervical Spondylotic Myelopathy: The Penang Hospital Experience Faruk NA , Wang CS, Khoo EH, Zulkiflee O

POSTER PRESENTATION

Trauma

Poster ID	Poster
PT01A	Fishing A Broken "Gamma-Stryker" Nail Amber H , Kumar CS, Yohan K
PT01B	Outcome Of Lateral Closed Wedge Osteotomy And Posterolateral Plating For Correction Of Malunion Supracondylar Humerus In Adult: A Case Series Aziah AA , Shukrimi MA, Ardilla HAR, Mohd Azril MA
PT01C	Unstable Scapulothoracic Dissociation: Surgical Approach And Technique Aziah AA , Aminudin CA, Ahmad AK, Mohd Adham SA, Sazali S
PT01D	Non-Vascularized Autologous Fibular Graft And Stable Fixation With Locking Compression Plate (LCP) For Treatment of Long Segment Tibial Bone Loss Ewe B , Chua HS, Devarani P, Ooi CL, Zulkiflee O
PT02A	Posterior Tibial Plateau Fracture Treated With Posterior Approach: A Case Report Chua CG , Radzeli R, Yazid MD
PT02B	Closed Subtalar Dislocation With Concomitant Fractures Of Talus And Navicular: A Rare Injury Chung WH , Eo CK, Lim HC, Anizar-Faizi A, Suresh C
PT02C	Complex Spino-Pelvic Dislocation : A Case Report Lim KK , Avthar S, Ngiam CJ, Lau HY, Ganesan S

Poster ID	Poster
PT02D	The Usage Of Limb Reconstruction System And Ilizarov External Fixator In Management Of Complex Hip Disorders Raghavan S , Avthar S, Mustapha N, Danappal S, Lee JA, Manickam T
PT03A	Proximal Femoral Locking Plate In Management Of Comminuted Proximal Femur Fractures Vincent J , Avthar S, Ng MG, Kannappan S, Lim HK, Mohd Faiz MK
PT03B	Transscaphoid Perilunate Fracture-Dislocation – An Inconspicuous Injury: A Case Report Eo, CK ; Chung, WH; Lim, HC; Anizar, F; Suresh, C.
PT03C	Case Report: Hahn Steinthal Fracture Eu WC , Hwang PX, Ong TK, Amir ON
PT03D	Case Series: Review Of Bone Morphogenetic Protein - Adjunct To Treatment Of Atrophic Non-Union Of Supracondylar Femur With Bone Loss Eu WC , Wong KA, Leow VC
PT04A	Influence Of Tip-Apex Distance In Intertrochanteric Fracture Fixation In Malaysian Population Goh KL , Zamzuri Z, Mohamed Azril MA, Mohd Ariff S
PT04B	Achondroplasia: The Uncommon Fracture Pattern And Its Management - A Case Report Jayaletchumi G , Hafizatul A, Lee SA, Shukur A, Sharifudin S