





Prof Dr Nazri Mohd Yusof Sultan Ahmad Shah Medical Centre @ IIUM

Open Fracture Tibia: How I debride and stabilized



# Open fracture

- Severe injury
- Many complications
- Poor outcome

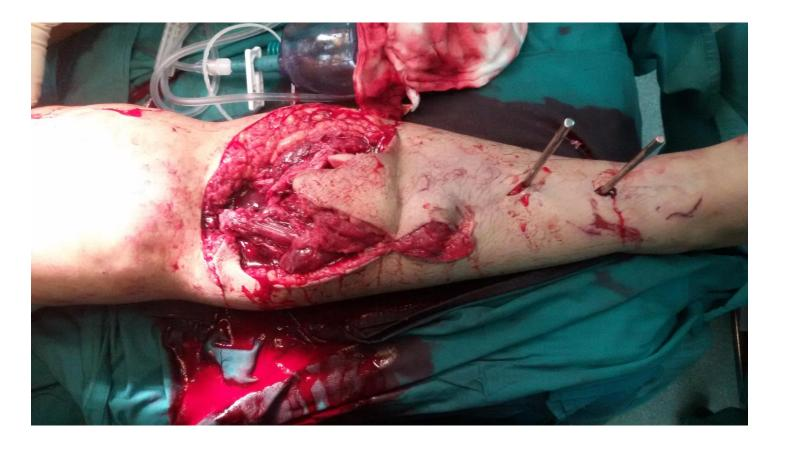



#### Aim

- Save life
  - Mangled extremity score
- Save limb
  - Prevent infection
- Return of function
  - Promote fracture healing
  - Rehabilitation

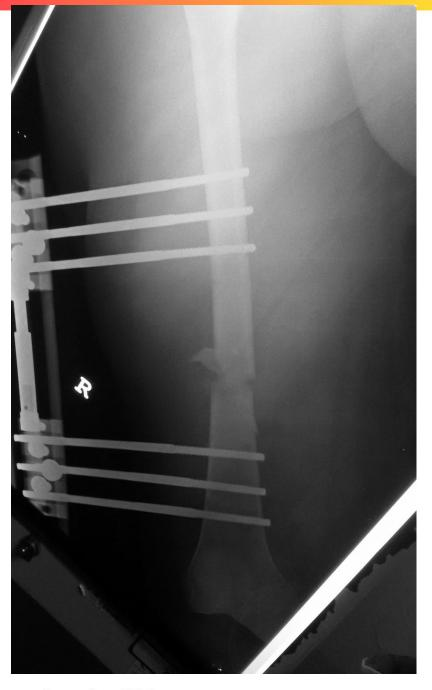



### STAGED SURGERY

Debridement

Soft tissue reconstruction

Bone reconstruction



#### WOUND EXTENTION

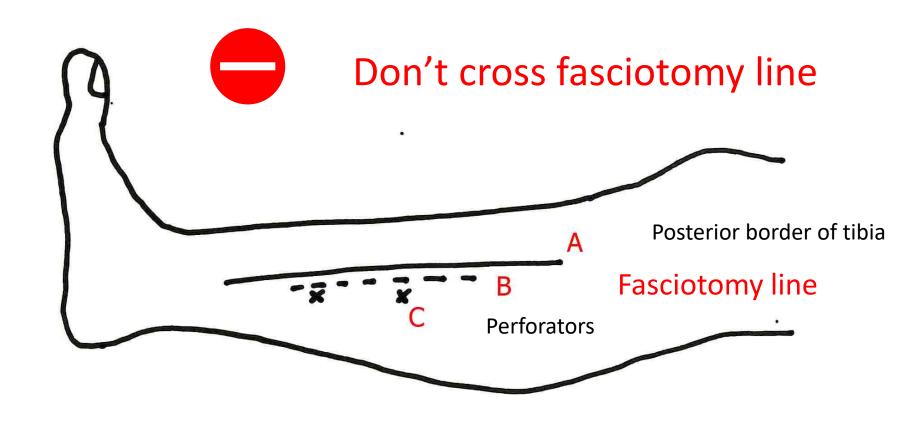



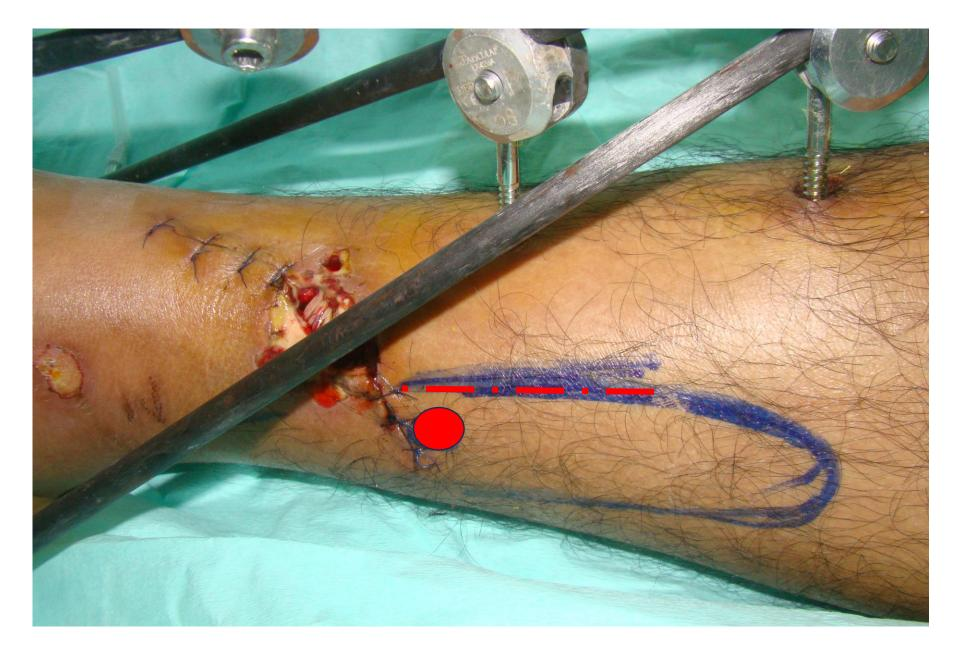



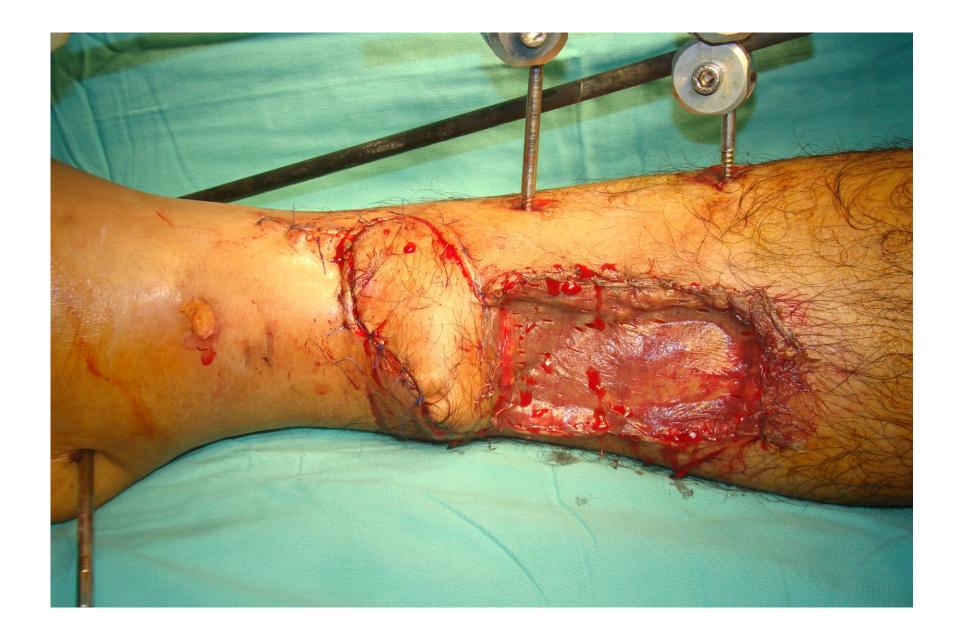



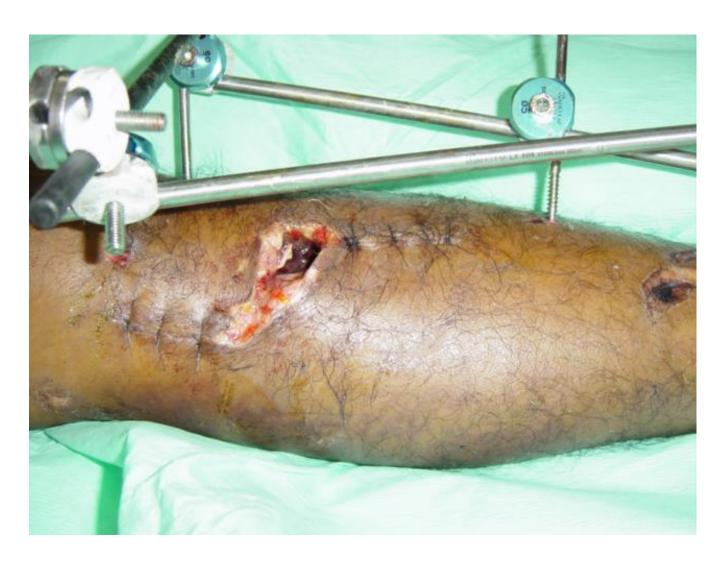

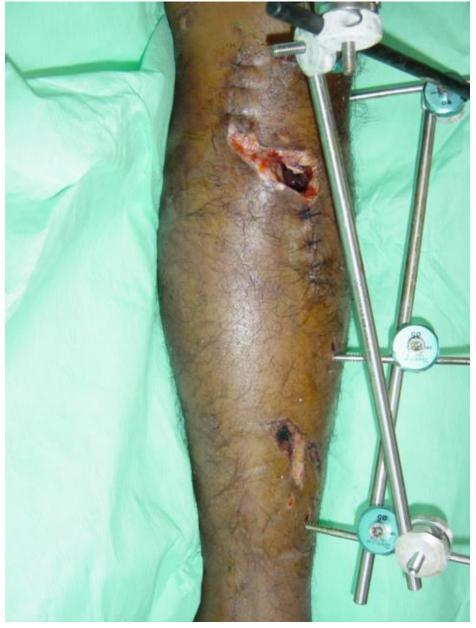



# ASSESSMENT OF INJURY IS DONE DURING SURGERY

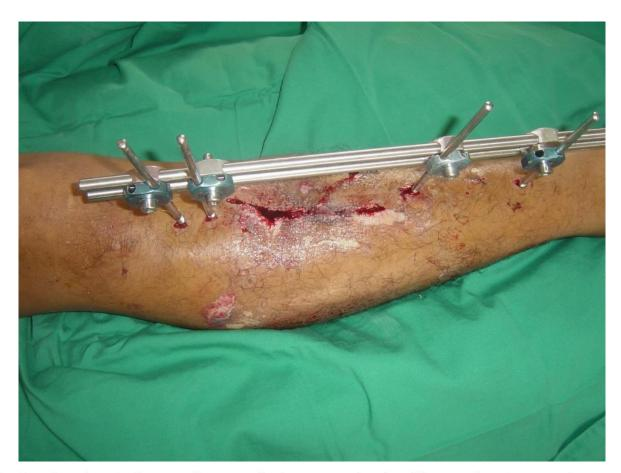

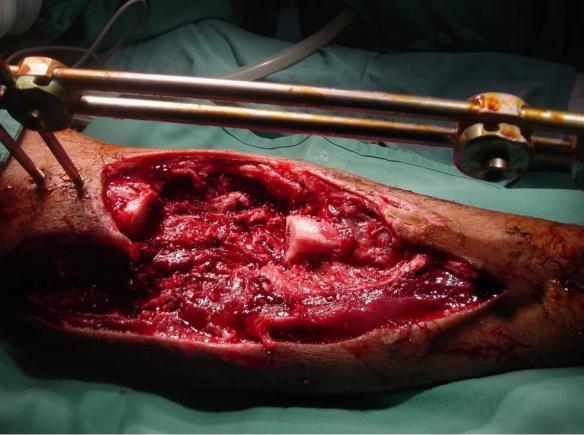

**52nd Malaysian Orthopaedic Association** Annual Scientific Meeting & Annual General Meeting **2023** 



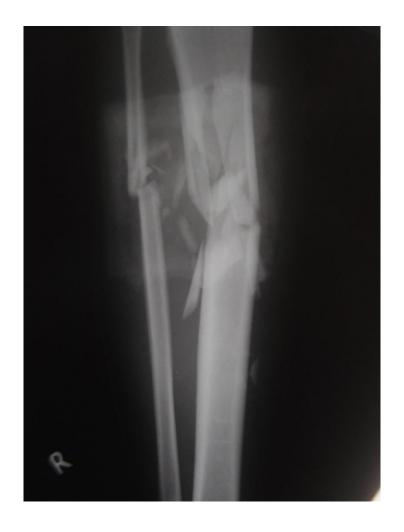

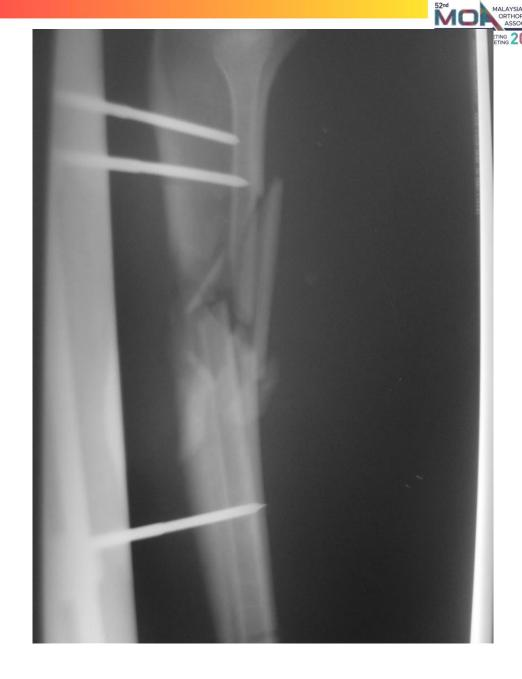











52nd Malaysian Orthopaedic Association Annual Scientific Mee



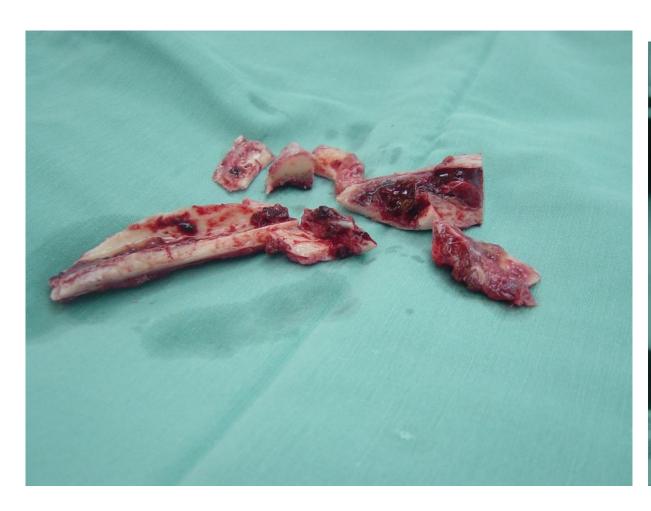

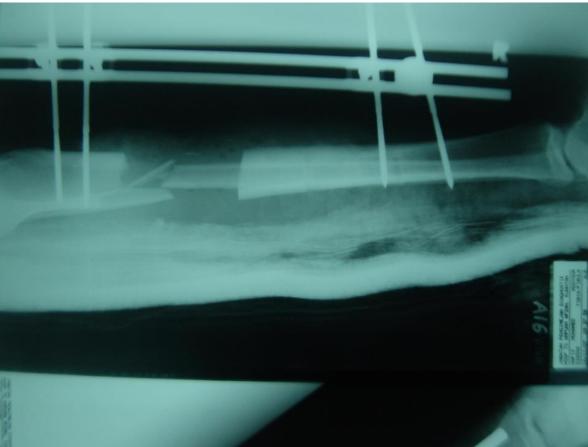



#### Stabilisation

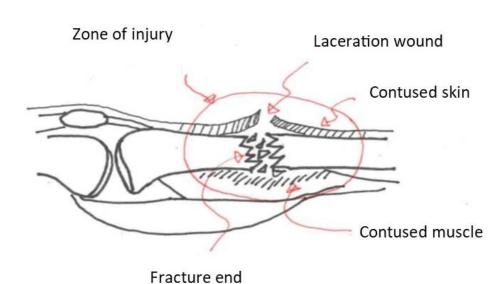

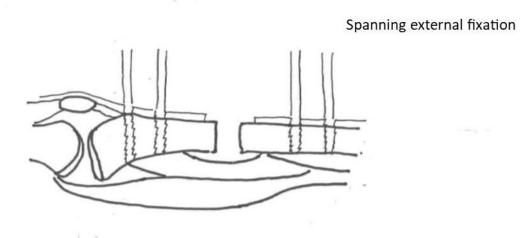

Post debridement







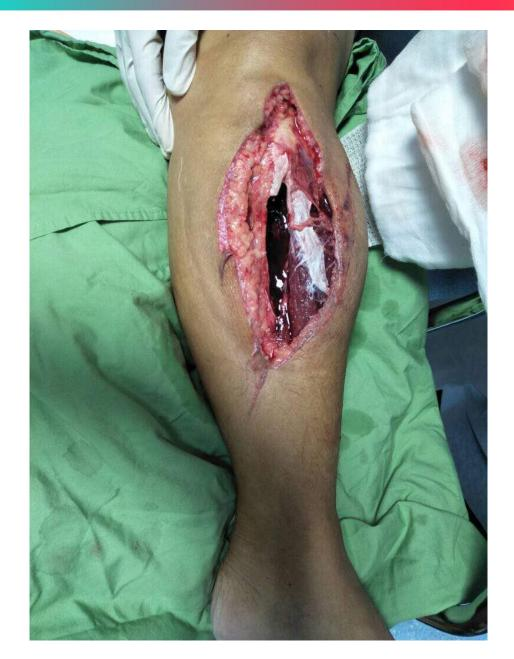

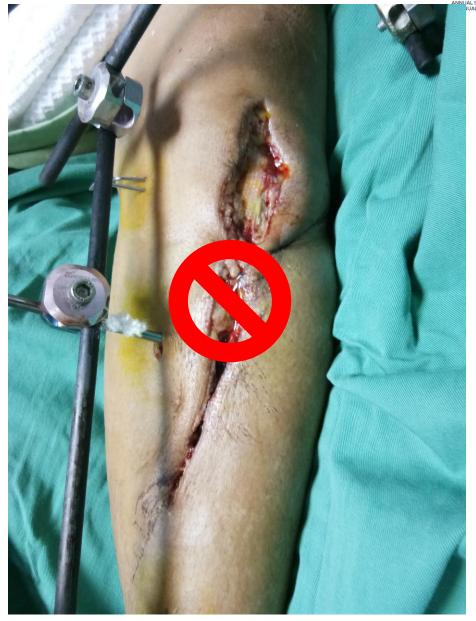



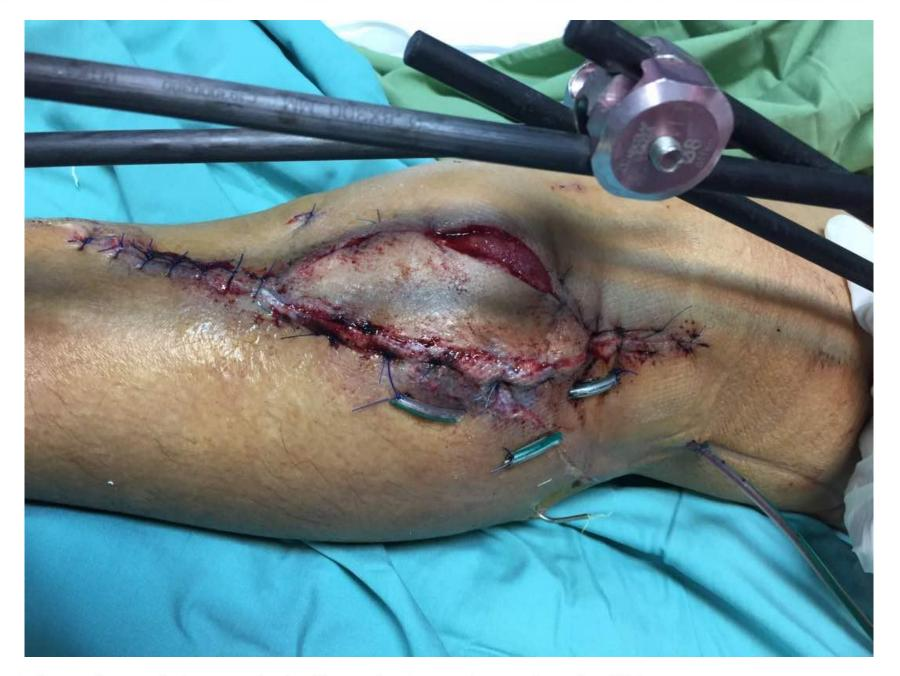

**52nd Malaysian Orthopaedic Association** Annual Scientific Meeting & Annual General Meeting **2023** 



# Cross ankle

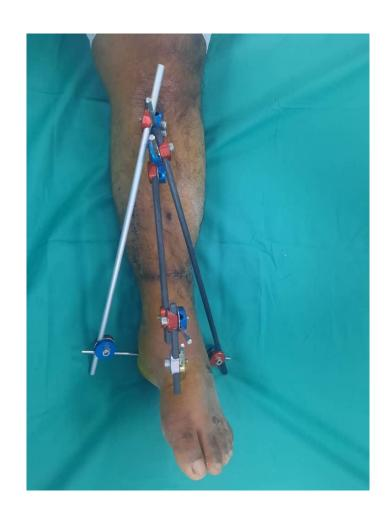

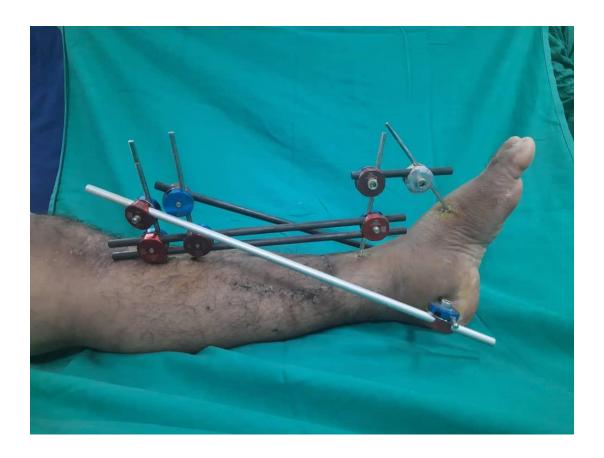



## Cross knee

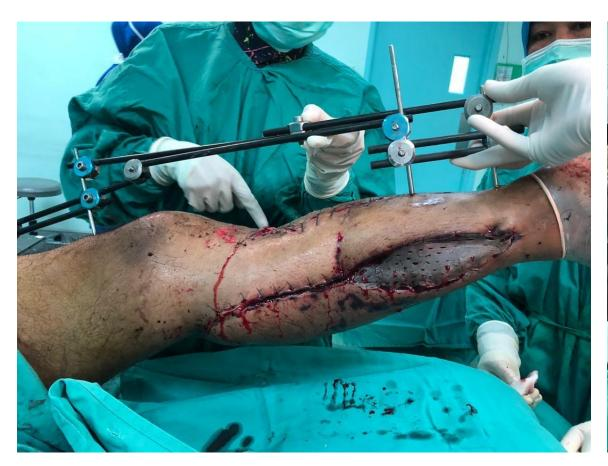

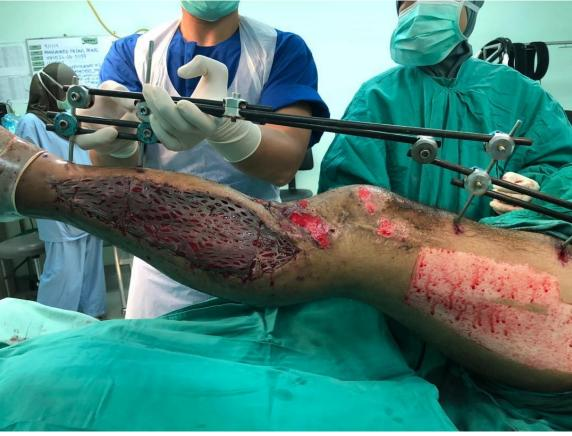



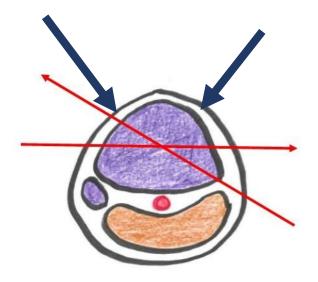

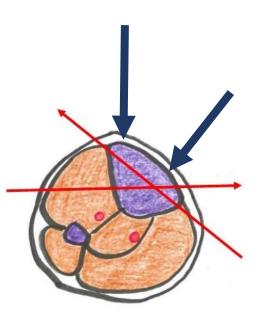

# Safe corridor

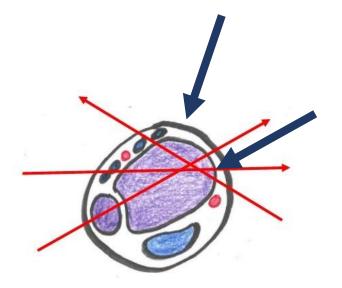



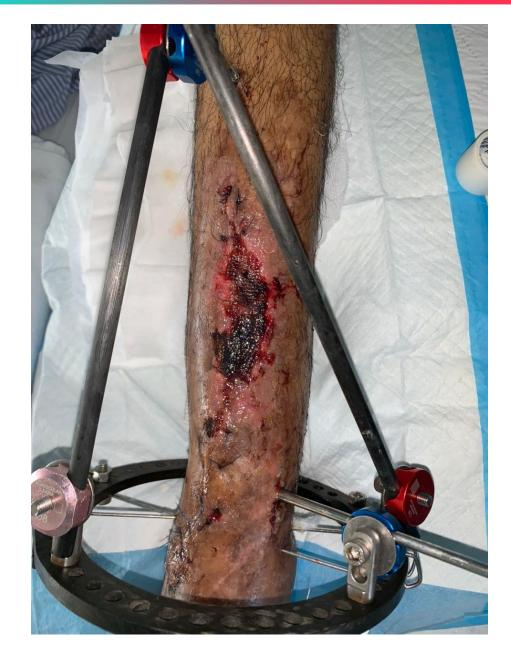

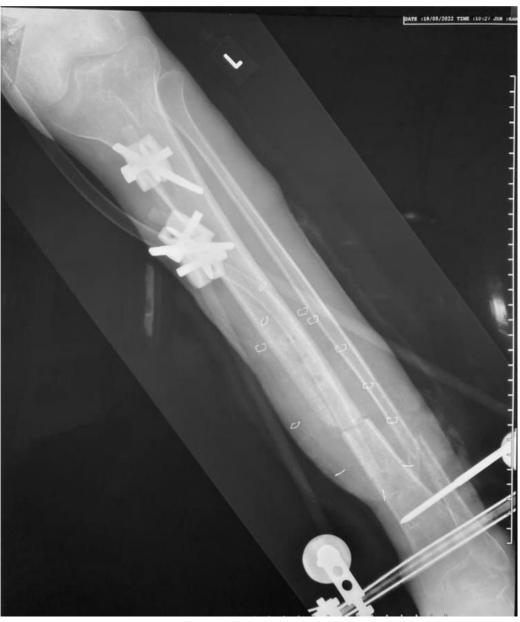



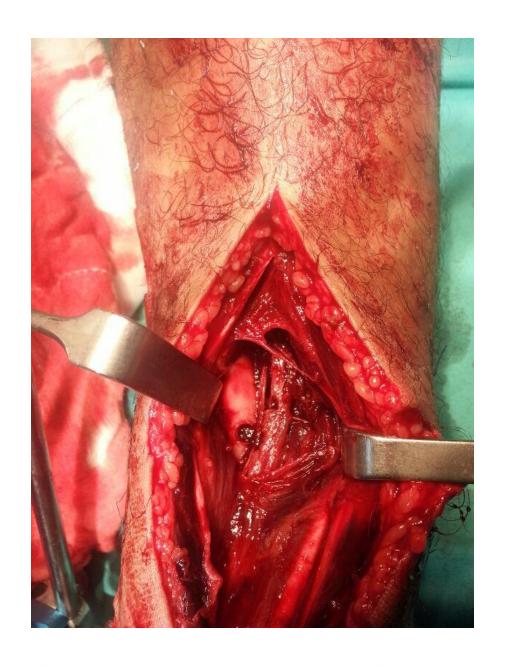











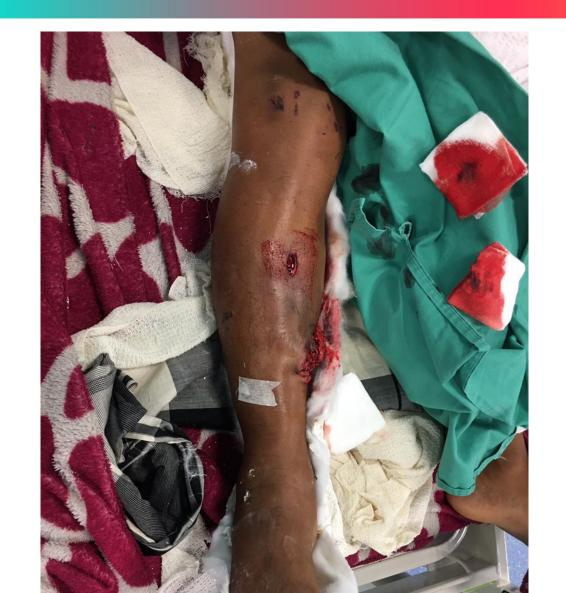

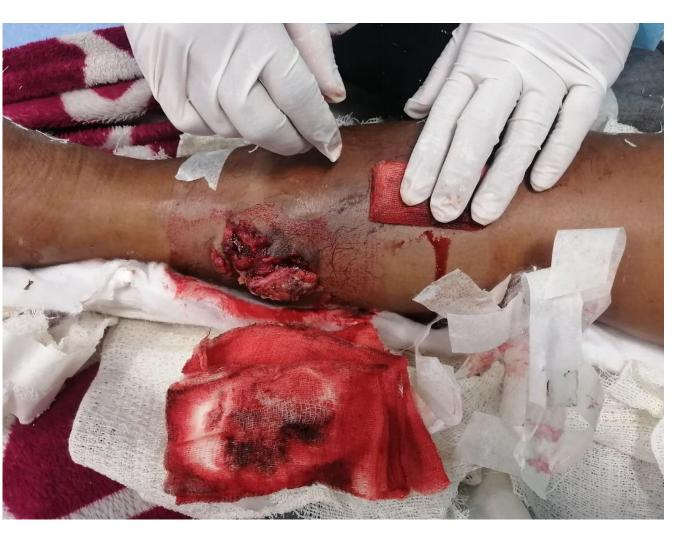

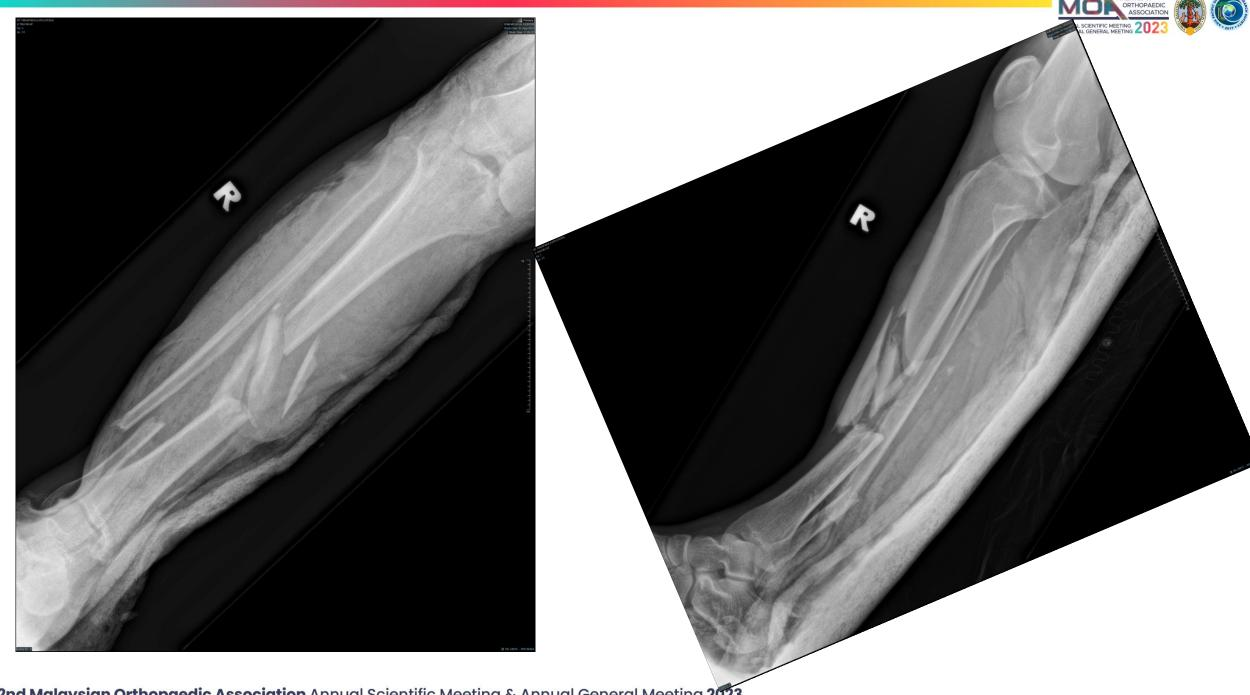

52nd Malaysian Orthopaedic Association Annual Scientific Meeting & Annual General Meeting 2023



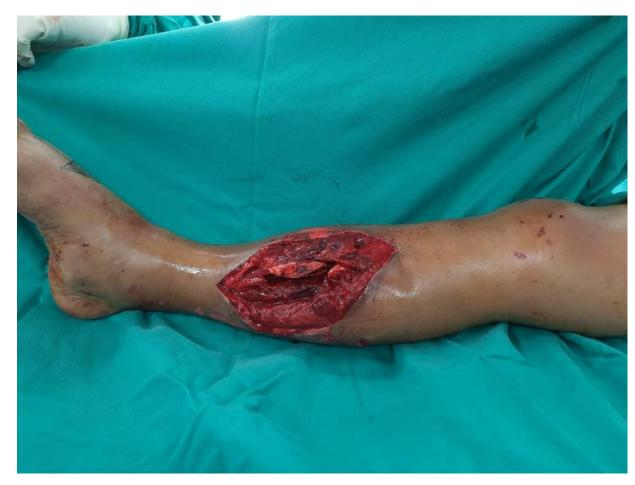

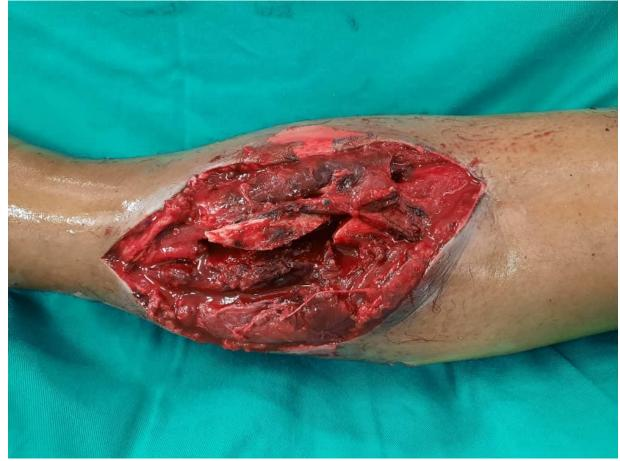

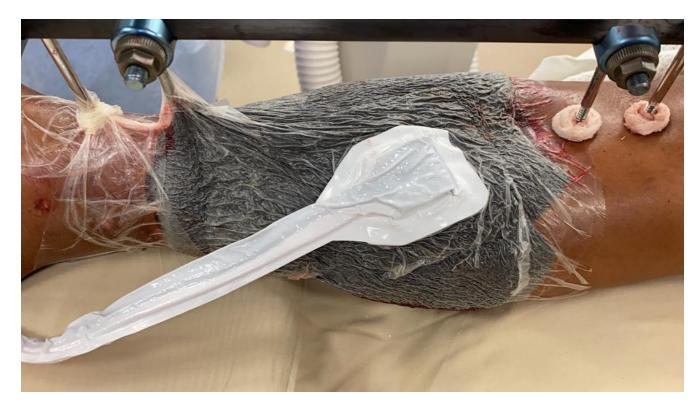

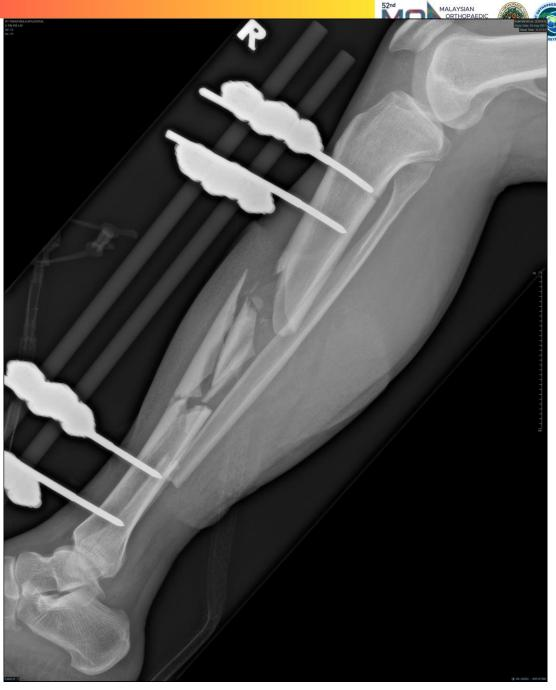



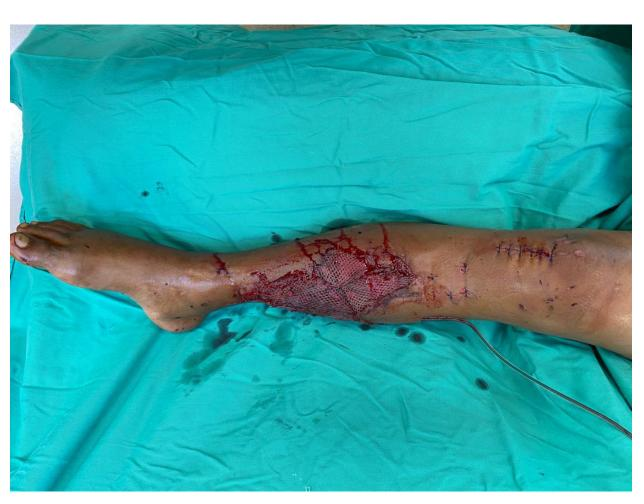

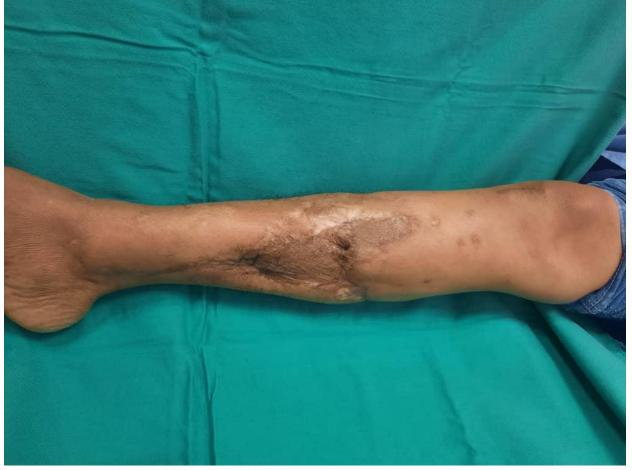



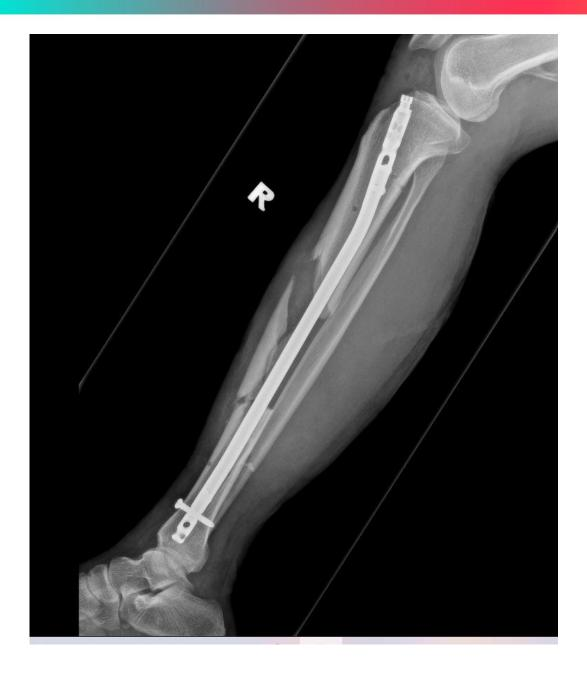

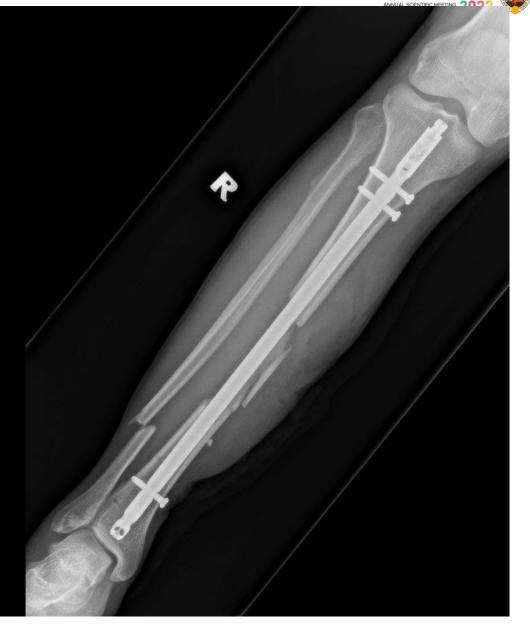



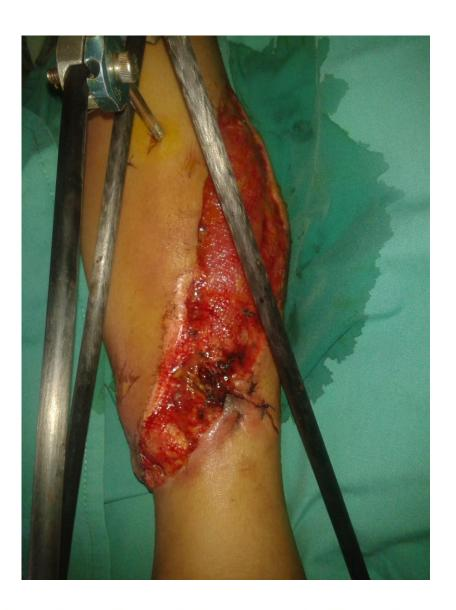

# Case 2

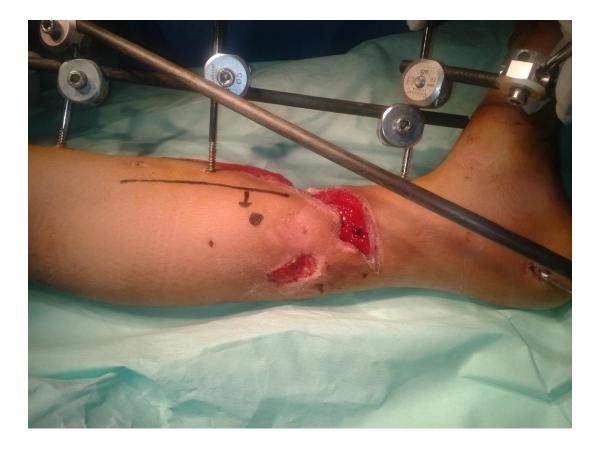



# Perforators and screw placement

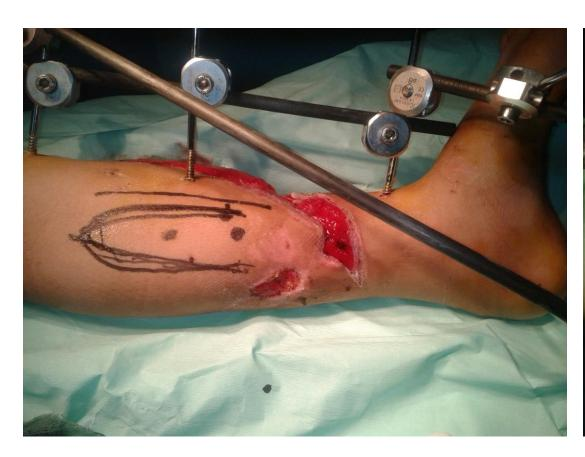

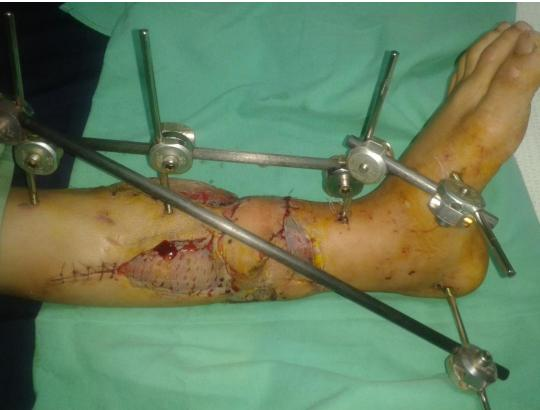

# Screw placement



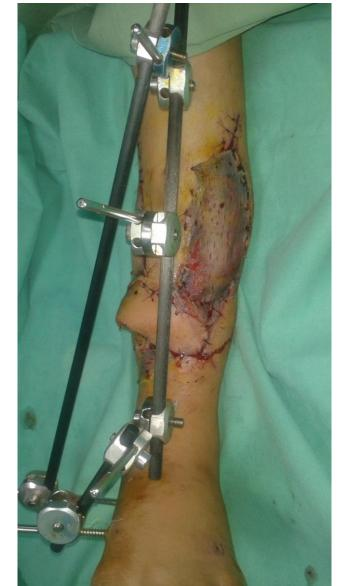

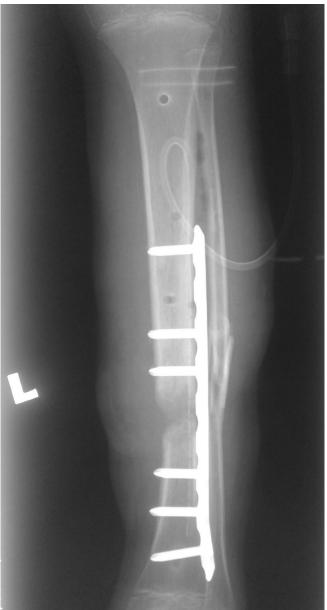

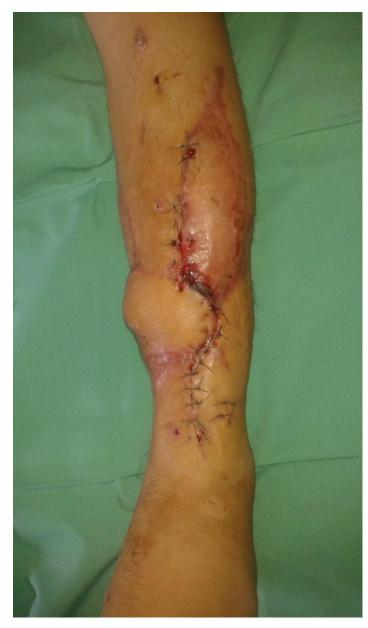









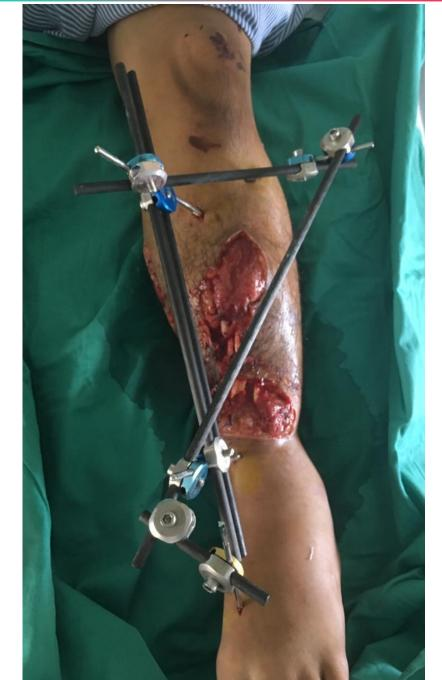

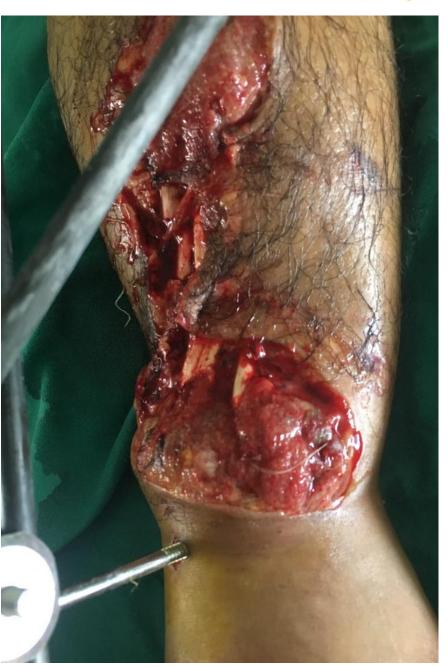

52nd Malaysian Orthopaedic Association Annual Scientific Meeting & Annual General Meeting 2023



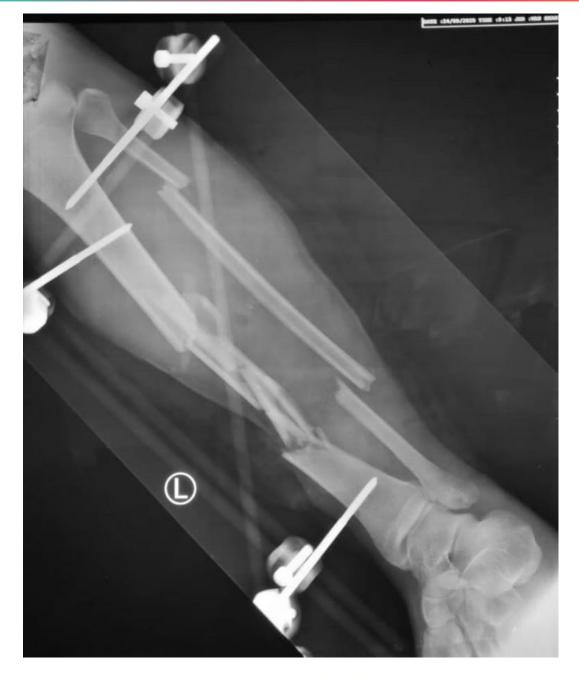

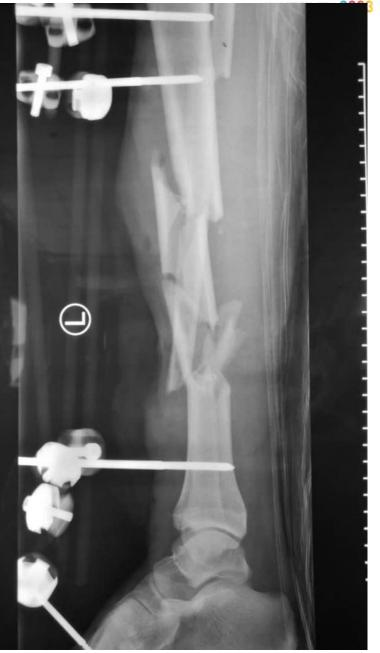

**52nd Malaysian Orthopaedic Association** Annual Scientific Meeting & Annual General Meeting **2023** 



# Inadequate debridement



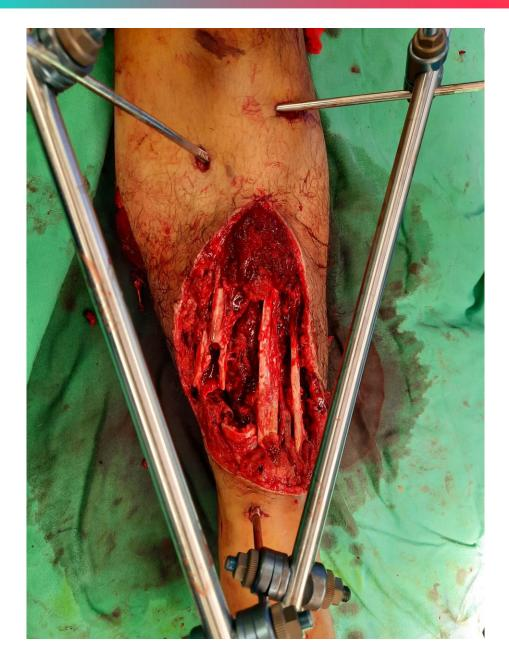

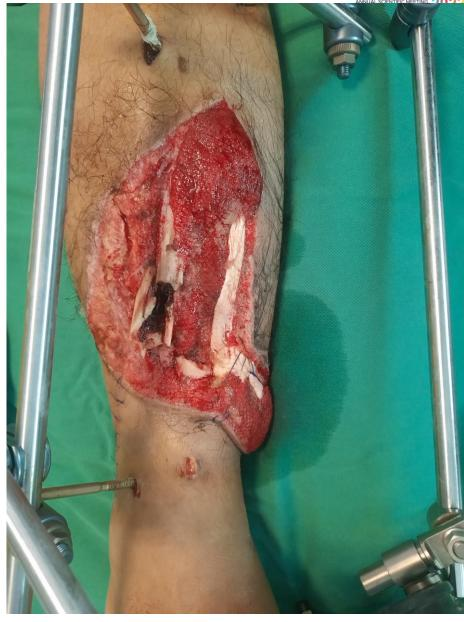



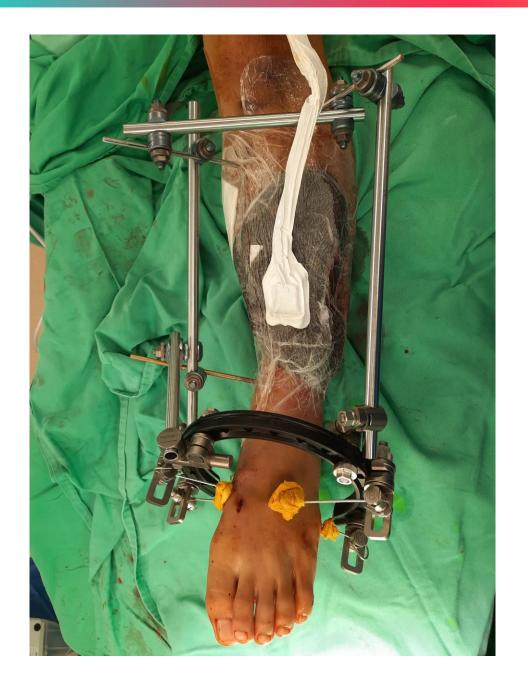

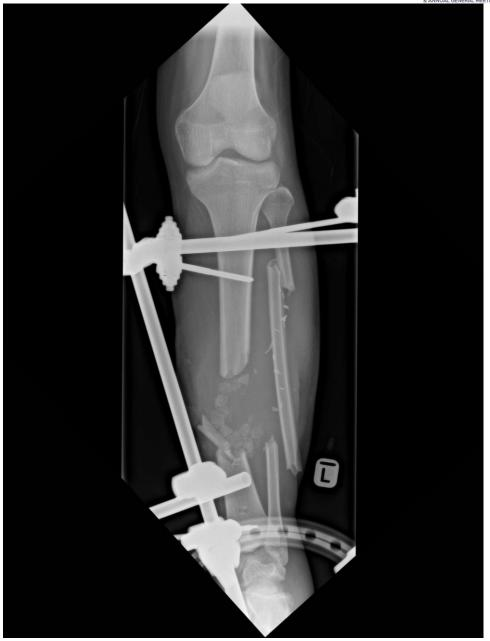

**52nd Malaysian Orthopaedic Association** Annual Scientific Meeting & Annual General Meeting **2023** 



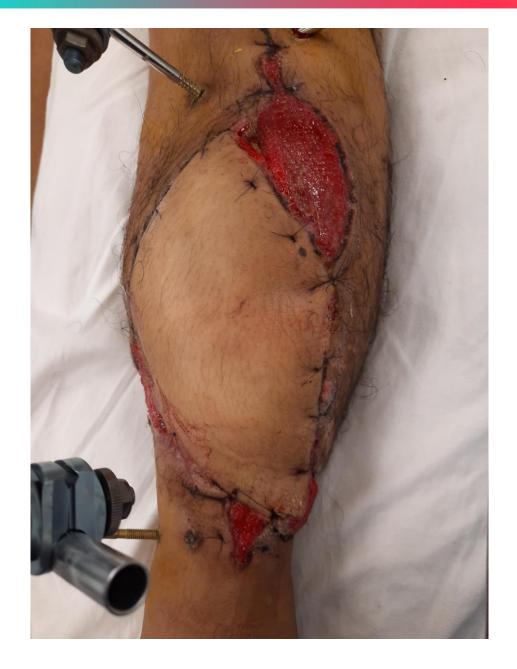

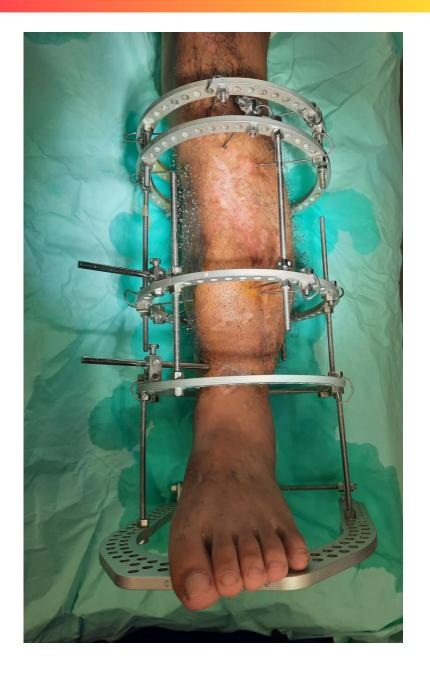



# Case 4

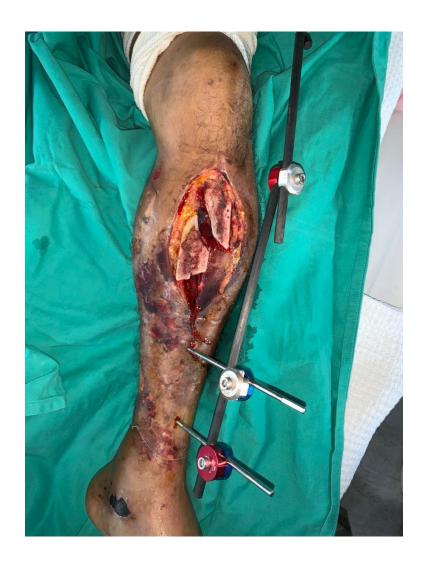

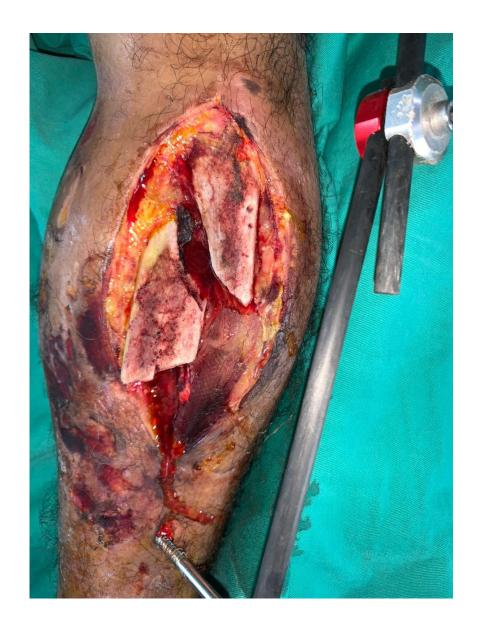



#### Mistake

- Inadequate exposure
- Inadequate debridement
- Screws within zone of injury



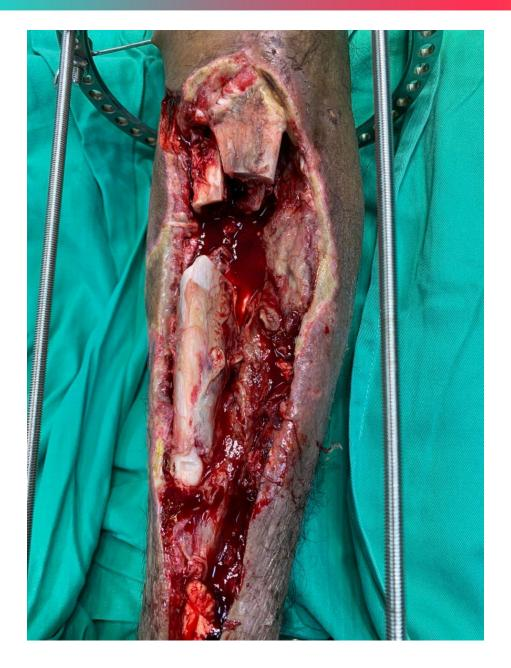

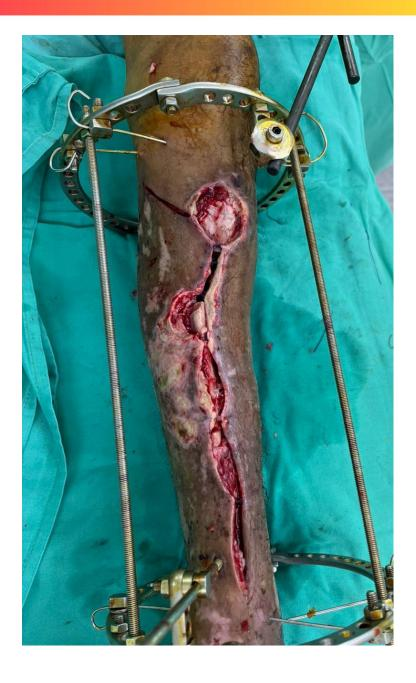



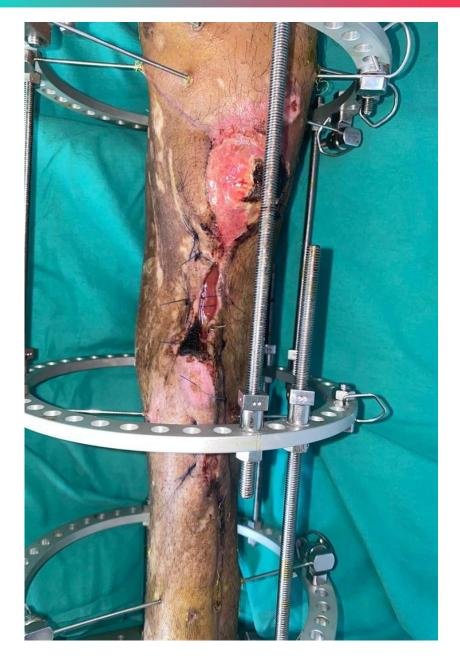

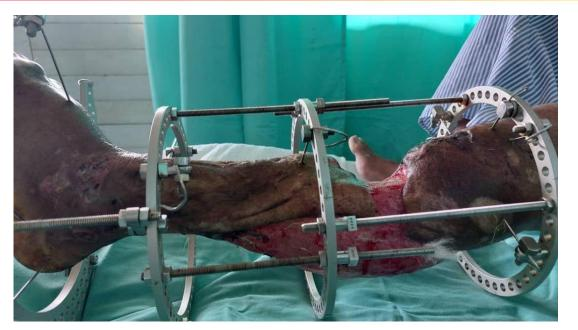

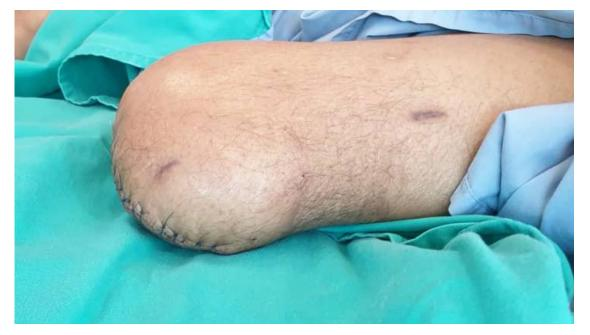



# Take home message

- Team of expert
  - Trauma surgeon
  - Plastic surgeon
  - Limb Reconstruction Surgeon



Medical officer / Trainee







