EVALUATION OF COLONY-STIMULATING FACTOR 1 IN INVASIVE BREAST CARCINOMA AND ITS ASSOCIATION WITH PROGNOSTIC PARAMETERS



Khairunisa Ahmad Affandi¹, Mohammad Faiq Sediqi¹, Naznin Binti Muhammad¹, Norlelawati A. Talib¹, Shahidah Che Al Hadi², Suhaila Abdullah³

¹ Department of Pathology and Laboratory Medicine, Kulliyyah of Medicine, International Islamic University Malaysia (IIUM), Kuantan, Pahang, Malaysia

² Department of Surgery, Kulliyyah of Medicine, IIUM, Kuantan, Pahang, Malaysia ³ Department of Pathology, Hospital Tengku Ampuan Afzan, Kuantan, Pahang, Malaysia

Introduction

There were 2.1 million new cases of breast cancer in 2018 worldwide. About 60-75% of breast cancers are of invasive carcinoma of no special type (NST). Recent research has focused cancer on tumour microenvironment (TME) and the crosstalk between the cell constituents within the TME. Colony-stimulating factor 1 (CSF-1) is secreted by breast cancer cells and is the primary cytokine regulating tumour-associated macrophages (TAMs) in TME which provide protumorigenic milieu. This study aimed to evaluate the CSF-1 gene expression in invasive breast carcinoma and its association with pathological prognostic parameters.

Methodology

This study was a cross-sectional study involving 128 formalin-fixed paraffin-embedded mastectomy cases diagnosed as invasive breast carcinoma NST. The cancer cells were stained with anti-CSF-1 immunohistochemical antibody, and the staining intensity was evaluated and scored into low (score 0-1) and high expression (score 2-3) (Figure 1).

Results

All cases showed CSF-1 expression (Figure 2). Ninetythree cases expressed high CSF-1. High CSF-1 expression was significantly associated with tumour grade (p=0.008). High CSF-1 expression was seen in 58 (79.5%) tumours with histological grade 2 and 29 (72.5%) with histologic grade 3, respectively. High CSF-1 expression was significantly associated with positive HER-2 (40 cases (87%), p=0.007) (Table 1).

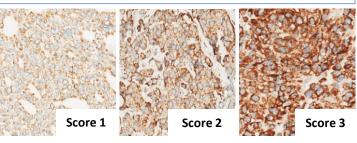

Figure 1: Intensity of CSF-1 staining in tumour cells.

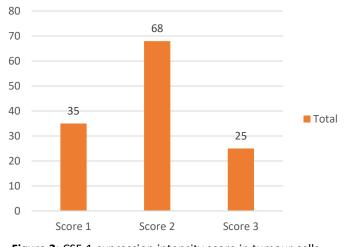

Figure 2: CSF-1 expression intensity score in tumour cells.

 Table 1: Association between CSF-1 expression and pathological prognostic factors.

	CSF-1 ex	CSF-1 expression p-value		
	Low; n (%)	High; n (%)		
Histological grade				
Grade 1	9 (60)	6 (40)	0.008	
Grade 2	15 (20.5)	58 (79.5)		
Grade 3	11 (27.5)	29 (72.5)		
HER2				
Positive	6 (13.0)	40 (87.0)	0.007	
Negative	29 (35.4)	53 (64.6)		

Discussion

Tumour cells secrete CSF-1 and is received by TAMs. In turn, TAMs secrete epidermal growth factor (EGF) which further promotes the expression of CSF-1 by tumour cells and thereby generating a positive feedback loop. The EGF/CSF-1 positive-feedback loop enhances the survival and proliferation of tumour cells as well as facilitate tumour cells to metastasize to secondary organs (Williams et al., 2016).

Our study findings demonstrated high level of CSF-1 expression is associated with poorer prognosis such as higher histological grade and HER2 positivity. The limitation of our current study is it focused on primary breast cancers and excluded the metastatic breast cancers. Future studies on metastatic breast cancers shall be conducted as metastatic tumours show higher CSF-1 expression of CSF-1 compared to non-metastatic cancers (Richardsen et al., 2015).

Conclusion

This research revealed that high CSF-1 expression is associated with poor prognostic parameters. Therefore, evaluation of CSF-1 expression will be a useful prognostic marker and may serve as potential cellular target for novel treatment modality in invasive breast cancers.

References

- Bray, F., Ferlay, J., Soerjomataram, I., Siegel, R. L., Torre, L. A., and Jemal, A. (2018). Global cancer statistics 2018: GLOBOCAN estimates of incidence and mortality worldwide for 36 cancers in 185 countries. *CA: A cancer journal for clinicians* 68, 394-424.
- 2. Soysal, S. D., Tzankov, A., and Muenst, S. E. (2015). Role of the tumor microenvironment in breast cancer. *Pathobiology* 82, 142-152.
- Richardsen, E., Uglehus, R. D., Johnsen, S. H., and Busund, L. T. (2015). Macrophage-colony stimulating factor (CSF1) predicts breast cancer progression and mortality. *Anticancer research* 35, 865-874.
- Williams, C. B., Yeh, E. S., and Soloff, A. C. (2016). Tumorassociated macrophages: unwitting accomplices in breast cancer malignancy. *NPJ breast cancer* 2, 1-12.



MRS 2022 Abstract Book

Long press to identify QR code Scan code to read



EVALUATION OF COLONY-STIMULATING FACTOR 1 IN INVASIVE BREAST CARCINOMA AND ITS ASSOCIATION WITH PROGNOSTIC PARAMETERS

Khairunisa Ahmad Affandi¹, Mohammad Faiq Sediqi¹, Naznin Binti Muhammad¹, Norlelawati A. Talib¹, Shahidah Che Al Hadi², Suhaila Abdullah³

 ¹ Department of Pathology and Laboratory Medicine, Kulliyyah of Medicine, International Islamic University Malaysia (IIUM), Kuantan, Pahang, Malaysia
 ² Department of Surgery, Kulliyyah of Medicine, IIUM, Kuantan, Pahang, Malaysia
 ³ Department of Pathology, Hospital Tengku Ampuan Afzan, Kuantan, Pahang, Malaysia

Introduction: There were 2.1 million new cases of breast cancer in 2018 worldwide. About 60-75% of breast cancers are of invasive carcinoma of no special type (NST). Recent cancer research has focused on tumour microenvironment (TME) and the crosstalk between the cell constituents within the TME. Colony-stimulating factor 1 (CSF-1) is secreted by breast cancer cells and is the primary cytokine regulating tumour-associated macrophages (TAMs) in TME which provide pro-tumorigenic milieu for tumour progression and metastasis. This study aimed to evaluate the CSF-1 gene expression in invasive breast carcinoma and its association with pathological prognostic parameters. Materials and Methods: This study was a cross-sectional study involving 128 formalin-fixed paraffin-embedded cases diagnosed as invasive breast carcinoma NST. The cancer cells were stained with anti-CSF-1 immunohistochemical antibody, and the staining intensity was evaluated and scored into low (score 0-1) and high expression (score 2-3). Results: Ninety-three cases expressed high CSF-1. High CSF-1 expression was significantly associated with tumour grade (p=0.008). High CSF-1 expression was seen in 58 (79.5%) tumours with histological grade 2 and 29 (72.5%) with histologic grade 3, respectively. High CSF-1 expression was significantly associated with positive HER-2 (40 cases (87%), p=0.007). Conclusion: This research revealed that high CSF-1 expression is associated with poor prognostic parameters. Therefore, evaluation of CSF-1 expression will be a useful prognostic marker and may serve as potential cellular target for novel treatment modality in invasive breast cancers.

Keywords: breast cancer; colony-stimulating factor 1, tumour microenvironment

Acknowledgement: This study was financially supported by SRG grant: SASMEC Research Grant (SRG-21-036-0036).

THEME: "HUMANISING MEDICAL EDUCATION: LESSONS LEARNT FROM THE PANDEMIC"



15TH DECEMBER 2022

💮 ιιυм







ANNIVERSAR

THEME: "HUMANISING MEDICAL EDUCATION: LESSONS LEARNT FROM THE PANDEMIC"



15TH DECEMBER 2022

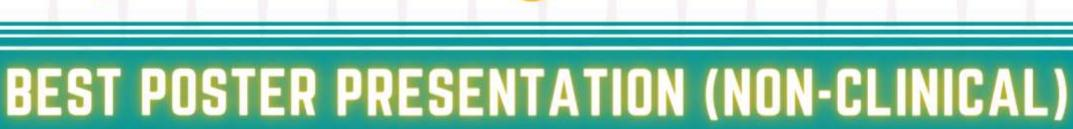











"HUMANISING MEDICAL EDUCATION: LESSONS LEARNT FROM THE PANDEMIC"

THEME: "HUMANISING MEDICAL EDUCATION: LESSONS LEARNT FROM THE PANDEMIC"



15TH DECEMBER 2022

IIUMEDIC.NET/MRS

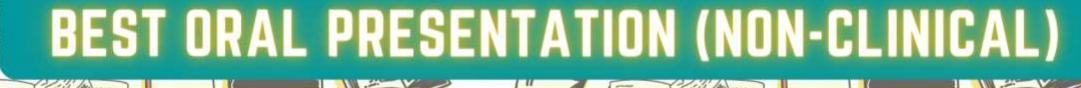



INTERNATIONAL VIRTUAL 2022 MEDICAL RESEARCH **SYMPOSIUM 15TH DECEMBER 2022** 3RD PLACE KHODIJAH BINTI ZULKIFLEE **NON-CLINICAL**

ONC179: CHRONIC POSTPARTUM ULTRASTRUCTURAL CHANGES OF MESENTERIC ARTERIES IN NΩ-NITRO-L-ARGININE METHYL ESTER HYDROCHLORIDE (L-NAME)-INDUCED GESTATIONAL HYPERTENSIVE RATS MODEL

"HUMANISING MEDICAL EDUCATION: LESSONS LEARNT FROM THE PANDEMIC"

ORAL PRESENTATION

=





THEME: "HUMANISING MEDICAL EDUCATION: LESSONS LEARNT FROM THE PANDEMIC"



15TH DECEMBER 2022



IIUMEDIC.NET/MRS





	the second se		
	202320-000		1 mm
- 12		1 18	ALC: 2. 2. 2.





THEME: "HUMANISING MEDICAL EDUCATION: LESSONS LEARNT FROM THE PANDEMIC"



15TH DECEMBER 2022

🌐 IIU/

IIUMEDIC.NET/MRS





<image><image>

=

3RD PLACE ASSOC. PROF. DR. MOHD ARIFF BIN CLINICAL ORAL PRESENTATION SHARIFUDIN

OC112: REAPPRAISAL OF THE USE OF X-RAYS IN ACUTE ANKLE AND MIDFOOT INJURIES. A PROSPECTIVE EVALUATION OF THE OTTAWA ANKLE RULES (OAR) IN A SINGLE TERTIARY TRAUMA CENTER

"HUMANISING MEDICAL EDUCATION: LESSONS LEARNT FROM THE PANDEMIC"



INTERNATIONAL VIRTUAL 2022 MEDICAL RESEARCH **SYMPOSIUM 15TH DECEMBER 2022 1ST PLACE**

OC194: COMPARISON OF FLOW GAP-RELATED ARTEFACT AND ITS TIME ACQUISITION IN BETWEEN PHASE CONTRAST AND TIME OF FLIGHT (TOF) MR CEREBRAL VENOGRAPHY IN 3T MR

"HUMANISING MEDICAL EDUCATION: LESSONS LEARNT FROM THE PANDEMIC"

	1521	7.7		
The subscription of the second	1 11	K /	ALC: THE ALC: NO.	

CLINICAL ORAL

PRESENTATION

='

=

DR. INTAN BAZILAH ABU BAKAR

